Paucity of biliary ducts: A rare etiology of neonatal cholestasis

Steven Cornell Figiel¹, Arie Franco^{1*}, Darko Pucar¹, Kristopher Neal Lewis¹, Jeffrey Roberts Lee²

1. Department of Radiology, Georgia Health Sciences University, Augusta, GA, USA

2. Department of Pathology, Charlie Norwood Veterans Affairs Medical Center, Augusta, GA, USA

* Correspondence: Arie Franco, M.D., Ph.D., Georgia Health Sciences University, Department of Radiology, 1120 15th Street, Augusta,

GA 30912, USA (Zerranco@georgiahealth.edu)

Radiology Case. 2012 Feb; 6(2):29-38 :: DOI: 10.3941/jrcr.v6i2.892

ABSTRACT

We report a case of a newborn with cholestasis that was diagnosed as nonsyndromic Alagille syndrome. The main feature of the disease is a paucity of biliary ducts. There are two known types of the disease: the syndromic type which is associated with other congenital defects and the nonsyndromic type without other anomalies detected at birth. We describe the case and discuss its clinical and radiologic findings. We also discuss the various etiologies of cholestasis that are included in the differential diagnosis.

CASE REPORT

CASE REPORT

A 6-week-old term male was referred to our institution for evaluation of jaundice since birth. On admission, his total bilirubin was 7.4 mg/dL (normal range 0.3-1.2 mg/dL) with a direct bilirubin of 5.8 mg/dL (normal below 0.2 mg/dL). His serum gamma-glutamyl transferase was 831 U/L (normal range below 34 U/L). The patient was originally treated with phototherapy, which did not result in improvement and on admission he was treated with Phenobarbital, again with no improvement.

The initial working diagnosis was biliary atresia and the patient underwent hepatobiliary scintigraphy which demonstrated absence of excretion of the radiotracer during the initial 4 hours of imaging with bowel visualized only after 24 hours, consistent with delayed biliary excretion. Biliary atresia was excluded (figure 1). In abdominal sonography the gallbladder could not be visualized (figure 2). The patient underwent percutaneous cholangiogram which demonstrated normal hepatic ducts, common bile duct, and gallbladder with normal drainage of the contrast to the duodenum (figure 3).

A liver biopsy was performed and demonstrated a paucity of the interlobular biliary ducts (figure 4). The patient had no cardiac abnormalities. Ophthalmologic examination was normal and no osseous abnormalities were seen on skeletal

Radiology Case. 2012 Feb; 6(2):29-38

radiography. The diagnosis of non-syndromic Alagille syndrome was made. The patient is being followed.

DISCUSSION

Alagille syndrome (AGS) is characterized by the paucity of interlobular biliary ducts and affects approximately one in 100,000 live births. The vast majority of patients present before six months of age with jaundice and failure to thrive or cardiovascular symptoms. Morbidity and mortality are linked to the severity of liver and/or cardiac involvement [1,2]. Currently no cure exists for AGS, and medical management is directed at treating disease in each affected organ system [3]. AGS is an autosomal dominant disease, with highly variable expression. Mutations in the JAG-1 gene on chromosome 20p12 are responsible for more than 90 percent of cases; others have mutations in NOTCH-2 [4].

Both syndromic and nonsyndromic forms of AGS have been differentiated from other causes of intrahepatic cholestasis in infancy. A liver biopsy often depicts bile duct paucity; however, this finding alone is not specific for AGS [5]. In the nonsyndromic form, the bile duct pathology is identical; however, there are no extrahepatic findings and currently there is no clinical, biochemical, radiological, or

histological test specific for AGS and diagnosis is based solely on the clinical phenotype [8].

In the syndromic form of AGS, congenital heart disease has been reported in up to 90% of cases. The most common heart abnormalities involve the pulmonary valve, pulmonary artery, and its branches with the most common finding being peripheral pulmonary stenosis [9]. Ophthalmological findings include defects of the anterior chamber (posterior embryotoxon, Axenfeld's anomaly, or Rieger anomaly), and retinal pigmentary changes [10]. In addition, evaluation of the biliary anatomy using diagnostic modalities including hepatobiliary nuclear scintigraphy, magnetic resonance cholangiopancreatography (MRCP), or endoscopic retrograde cholangiopancreatography (ERCP) can aid in a proper diagnosis. Patency of the extrahepatic biliary tree can be assessed by cholescintigraphy and patients with AGS will often show delayed visualization of the gastrointestinal tract [11]. MRCP fails to demonstrate the absence of bile ducts because these are barely visible in normal subjects. However, MR sequences without and with gadolinium injection show clear structural abnormalities of the liver, with a combination of tumor-like nodules centered on a hypertrophic portal vessel and areas of major atrophy generating a bright signal on T1 images [6]. In the case of AGS, ERCP will display marked diffuse narrowing of the extrahepatic biliary ducts and uniform narrowing of the intrahepatic ducts with reduced arborization [12]. In addition, ultrasonography (US) can display evidence of portal hypertension and can help to establish indications for hepatic transplantation [8]. Although these findings alone are not specific for AGS, in a cholestatic child, they help in establishing a diagnosis of AGS [8]. Therefore, diagnostic testing is important to exclude other causes of neonatal cholestasis and to evaluate for associated malformations.

Diagnosis is further complicated by the fact that there are over a hundred specific causes of neonatal cholestasis. Cholestasis results from diminished biliary flow and/or excretion caused by obstruction, infection, metabolic and genetic abnormalities [13].

Journal of Radiology Case Reports

Causes of obstructive neonatal cholestasis include biliary atresia (BA) and choledochal cysts. BA is a progressive, idiopathic, destructive disease of the extrahepatic biliary tree that presents with biliary obstruction in the neonatal period and is the most common cause of neonatal jaundice for which surgery is indicated [14]. BA has characteristic findings on histology and cholangiogram. The histology typically shows inflammation, portal tract fibrosis, cholestasis, and bile duct proliferation. The cholangiogram demonstrates loss of patency of the extrahepatic bile ducts [14]. In infants with BA, the gallbladder is usually either absent or irregular in shape on ultrasound (US) examination. Additional features on US can be identified to support the diagnosis of BA, including abnormal gallbladder size and shape, the "triangular cord" sign, gallbladder contractility, absence of the common bile duct, and enlarged hepatic artery [15]. The triangular cord sign is a triangular echogenic focus seen just above the porta hepatis on US scan. Its presence is highly suggestive of biliary atresia [15]. Patency of the extrahepatic biliary tree can be further assessed by hepatobiliary scintigraphy. Failure of radiotracer excretion after 24 hrs suggests BA, but does not diseases. Conversely, if scintigraphy exclude other demonstrates definite excretion of the radiotracer from the liver to the small bowel, patency is established, and BA is very unlikely. In addition, if the diagnosis of BA is suspected an endoscopic retrograde cholangiopancreatography (ERCP) can be used to demonstrate biliary patency. ERCP findings suggestive of BA include: absence of the biliary tree and opacification of the distal common duct and gallbladder without visualization of the main hepatic duct [16]. Choledochal cysts are a rare but treatable cause of conjugated hyperbilirubinemia. Most affected infants have diffuse enlargement of the common bile duct, which can usually be detected by US. US findings suggestive of choledochal cysts include larger commom bile duct, dilated intrahepatic bile ducts, and normal appearing gallbladder [17].

Bacterial, protozoal, and viral infections can result in cholestasis. Common congenitally acquired pathogens include toxoplasmosis, rubella, cytomegalovirus, herpes, and syphilis. Cranial imaging is performed on neonates with toxoplasmosis to assess focal brain lesions or hydrocephalus. Abnormalities on CT and MRI neuroimaging may include: intracranial calcifications, hydrocephalus, and cortical atrophy [18]. In regards to newborns with clinical findings compatible with intrauterine rubella infection, structural defects include hearing loss, cardiac and vascular anomalies, eye lesions, and central nervous system abnormalities [19]. Cytomegalovirus has emerged as the most common congenital viral infection. A wide range of abnormalities of the brain may be detected on CT imaging. These abnormalities cranial include periventricular leukomalacia and cystic abnormalities, periventricular calcifications, ventriculomegaly, vasculitis, neuronal migration abnormalities, and hydranencephaly. Brain imaging with enhanced computerized tomography (CT) or magnetic resonance imaging (MR) is recommended to determine the location and extent of brain involvement [20]. Neonatal infection with herpes simplex virus (HSV) occurs in 1 out of every 3200 to 10,000 live births. The imaging findings of neonatal HSV central nervous system disease are variable. Neuroimaging may be normal early in the course of the disease. Several days to a week into illness, neuroimaging studies may show parenchymal attenuation abnormalities, parenchymal atrophy, parenchymal contrast enhancement, leptomeningeal contrast enhancement, extra-axial fluid collections, and parenchymal calcification. In addition to the classic temporal lobe destructive lesions, imaging abnormalities may be multifocal [21]. Chest radiographs may demonstrate bilateral, diffuse pneumonitis in neonates with primary HSV pneumonia or in infants with disseminated HSV disease. In addition, abdominal ultrasonography in neonates with HSV hepatitis and acute liver failure may demonstrate ascites and an enlarged liver [22]. Congenital syphilis may demonstrate abnormal long-bone radiographs. Findings may include metaphyseal lucent bands, symmetric localized demineralization and osseous destruction of the medial portion of the proximal tibial metaphysis (Wimberger sign), metaphyseal serration ("sawtooth metaphysis," or Wegener sign), diaphyseal periostitis with new bone formation, and irregular areas of increased density and rarefaction ("motheaten" appearance) [23].

Neonatal excretion of conjugated bilirubin is impaired in a number of metabolic disorders including galactosemia, tyrosinemia, disorders of lipid metabolism (Niemann-Pick disease, Gaucher disease), Caroli's disease, alpha-1-antitrypsin deficiency, neonatal hemochromatosis, and cystic fibrosis.

Galactosemia is a disorder of carbohydrate metabolism that causes neonatal cholestasis. Galactosemia is the result of deficiency of galactose-1-uridyl transferase. Affected infants present with mixed hyperbilirubinemia after the onset of galactose-containing feedings. The diagnosis is suggested by the presence of reducing substances in the urine and is confirmed by an assay of galactose-1-phosphate uridyl transferase activity in erythrocytes, leukocytes, or liver. However, ultrasound and CT findings such as a fatty liver and evidence of portosystemic shunt vessels are also indicative of galactosemia [24].

Tyrosinemia is disorder of amino acid metabolism and another potential source of neonatal cholestasis. It is caused by deficiency of fumarylacetoacetate hydrolase (FAH), and presents in infancy. It is characterized by progressive liver disease, renal tubular acidosis, and neurologic impairment [25].

Disorders of lipid metabolism, including Gaucher disease (GD) and Niemann-Pick disease (NPD), can occasionally present with cholestasis. GD is an inborn error of metabolism that affects the recycling of cellular glycolipids. Glucocerebroside and several related compounds that are ordinarily degraded to glucose and lipid components accumulate within lysosomes. GD involves the visceral organs, bone marrow, and bone in all affected patients. The initial radiology assessment should include various examinations to evaluate liver and spleen volume and the extent and severity of skeletal disease. Computed tomography (CT) or magnetic resonance imaging (MRI) of the liver and spleen can help determine the severity of hepatosplenomegaly, evaluate for cirrhosis and hepatic or splenic fibrosis. Ultrasound may also be used to measure organomegaly [26]. NPD is a group of autosomal recessive disorders associated with splenomegaly, variable neurologic deficits, and the storage of sphingomyelin. Storage of sphingomyelin in pulmonary macrophages leads to interstitial lung disease, which can be observed on chest radiographs or CT [27].

Journal of Radiology Case Reports

Caroli's disease is a congenital disorder associated with multifocal, segmental dilatation of large intrahepatic bile ducts [28]. The condition is usually coupled with polycystic renal disease of varying severity. The diagnosis of Caroli's disease is established by imaging studies that demonstrate bile duct ectasia and irregular, cystic dilation of the large proximal intrahepatic bile ducts with a normal common bile duct. These findings can be observed on ultrasound, ERCP, and MRCP [28].

Alpha-1-antitrypsin deficiency (ATT), can also produce neonatal cholestasis. AAT is an antiprotease and the natural inhibitor of the serine proteases released by activated neutrophils. Other clinical presentations among newborns consist of hepatomegaly with elevated aminotransferase levels and early evidence of moderate to severe liver disease with ascites and bleeding diathesis [29]. Diagnosis is based primarily on spirometery to test pulmonary function; however, it has been suggested that a chest CT may demonstrate decreased lung density in some cases of ATT [30].

Neonatal hemochromatosis is a rare disorder characterized by extrahepatic iron accumulation and liver failure [31]. The onset is prenatal, and newborns present with signs of severe liver failure, including coagulopathy, ascites, and hypoalbuminemia. Hyperbilirubinemia typically is both conjugated and unconjugated. The diagnosis may be suspected on the basis of the iron studies, but demonstration of extrahepatic iron on MRI is required for the diagnosis of neonatal hemochromatosis [31].

Cystic fibrosis (CF) is the most common fatal autosomal recessive disease among Caucasian populations, with a frequency of 1 in 2000 to 3000 live births. Signs and symptoms include persistent pulmonary infection, pancreatic insufficiency, and elevated sweat chloride levels. However, many patients demonstrate mild or atypical symptoms including neonatal cholestasis. CT is the current "gold standard" for assessment of lung morphology. MR is comparable to CT with regard to the detection of most morphological changes in the CF lung. It is thought to be less sensitive to detect small airway disease. Radiologic findings on plain film, CT, and MRI include linear atelectasis, dilated and thickened airways, and irregular peripheral opacities that may represent mucopurulent plugs. CT will also show airway dilatation, which can be detected as parallel lines or end-on ring shadows, bronchial wall thickening, mucopurulent plugs with post-obstructive air trapping, and cysts off the bronchial wall [32]. Additionally, ERCP can be used to demonstrate biliary patency. Cystic fibrosis patients will demonstrate multiple irregular filling defects throughout the biliary tree on ERCP representing thickened bile and mucus as well as stones [33].

Other inherited syndromes that may produce neonatal cholestasis include Dubin-Johnson syndrome, benign recurrent intrahepatic cholestasis, and familial hepatocellular cholestasis.

Dubin-Johnson syndrome is characterized clinically by mild icterus. Otherwise, patients are asymptomatic, although mild constitutional complaints such as vague abdominal pains and weakness can occur. Icterus can be so mild as to be noted only during intercurrent illnesses, pregnancy, or use of oral contraceptives [34]. CT of the liver in patients with Dubin-Johnson syndrome shows a significantly higher attenuation of the parenchyma compared with that of normal subjects [35].

Progressive familial intrahepatic cholestasis (PFIC) is a heterogeneous group of disorders characterized by defective secretion of bile acids or other components of bile. With the exception of benign recurrent cholestasis (BRIC), these disorders usually present during infancy or childhood, and are associated with growth failure and progressive liver disease. Ultrasonography of the liver and gallbladder is useful in determining biliary tract anatomy and differentiating from extrahepatic causes of cholestasis [36].

Idiopathic neonatal hepatitis is defined as prolonged conjugated hyperbilirubinemia without an obvious etiology. Characteristic findings on liver biopsy are multinucleated giant cells, variable inflammation with infiltration of lymphocytes, neutrophils, and eosinophils, and little or no bile duct proliferation. However, these findings also are seen in other conditions, including AAT deficiency and progressive familial intrahepatic cholestasis, among others. With continued improved diagnostic advances and identification of other specific causes, this entity, which is a diagnosis of exclusion, will become increasingly rare [37].

In conclusion, AGS is an autosomal dominant disorder with variable expression. Associated abnormalities include those of the liver, heart, eye, and skeletal features. The specific diagnosis of AGS is based solely on the clinical phenotype [8]. Thus, diagnostic testing is important to exclude other causes of cholestasis and to evaluate for associated malformations.

TEACHING POINT

Paucity of biliary ducts is a rare entity that manifests in the neonatal period as cholestasis. Two types of this entity are known: Alagille syndrome that is associated with congenital anomalies and the nonsyndromic type. The radiologist should consider this entity in the differential diagnosis among the numerous other etiologies of cholestasis.

REFERENCES

- Kamath BM, Poccoli DA. Heritable disorders of the bile ducts. Gastroenterol Clin North Am 2003; 32: 857-875. PMID: 14562578
- Krantz I, Piccoli D, Spinner N. Alagille syndrome. J Med Genet 1997; 34: 152-157. PMID: 9039994
- Kamath BM, Loomes KM, Piccoli DA. Medical management of Alagille syndrome. J Pediatr Gastroenterol Nutr. 2010; 50(6):580. PMID: 20479679
- 4. Oda T, Elkahloun AG, Meltzer PS, Chandrasekharappa SC. Identification and cloning of the human homolog (JAG1) of the rat Jagged1 gene from the Alagille syndrome critical region at 20p12. Genomics. 1997; 43(3):376. PMID: 9268641
- Hadchouel M, Hugon RN, Gautier M (1978) Reduced ratio of portal tracts associated to paucity of intrahepatic bile ducts. Arch Pathol Lab Med 102: 402. PMID: 580878
- 6. Krausé D, Cercueil JP, Dranssart M, Cognet F, Piard F, and Hillon P. MRI for Evaluating Congenital Bile Duct Abnormalities. Journal of Computer Assisted Tomography 2002; 26(4):541-552. PMID: 12218818

- Hadchouel M. Paucity of interlobular bile ducts. Semin Diagn Pathol. 1992 Feb;9(1):24-30. PMID: 1561486
- 8. Berrocal T, Gamo E, Navalon J, Prieto C, Al-Assir I, Cortes P, Pastor I, Hierro L. Syndrome of Alagille : radiological and sonographic findingds. European Radiology 1997: 7: 115-118. PMID: 9000411
- Silberbach M, Lashley D, Reller MD, et al. Arteriohepatic dysplasia and cardiovascular malformations. Am Heart Jf 1994; 127: 695-9. PMID: 8122623
- 10. Deprettere A, Portman B, Mowat A. Syndromic paucity of the intrahepatic bile ducts: diagnostic difficulty; severe morbidity throughout early childhood. J Pediatr Gastroenterol Nutr 1987; 6: 865-7. PMID: 3681572
- 11. De Benedictis FM, Bellucci M, Antonini C, Amici A. Hypoplasia of intra- and extrahepatic bile ducts associated with congenital abnormalities. Pediatr Med Chir. 1982 Sep-Oct;4(5):547-50. PMID: 6927355
- 12. Morelli A, Pelli MA, Vedovelli A, Narducci F, Solinas A, De Benedictis FM. Endoscopic retrograde cholangiopancreatography study in Alagille's syndrome: first report. Am J Gastroenterol. 1983 Apr; 78 (4): 241-4. PMID: 6837550
- Karpen SJ. Update on the etiologies and management of neonatal cholestasis. Clin Perinatol 2002; 29: 159-180. PMID: 11917736
- Haber BA, Russo P. Biliary atresia. Gastroenterol Clin North Am. 2003; 32(3):891. PMID: 14562580
- Humphrey TM, Stringer MD. Biliary atresia: US diagnosis. Radiology. 2007; 244(3):845. PMID: 17709832
- 16. Ohnuma N, Takahashi T, Tanabe M, Yoshida H, Iwai J. The role of ERCP in biliary atresia. Gastrointest Endosc. 1997; 45(5):365. PMID: 1936828
- Yamaguchi M. Congenital choledochal cyst. Analysis of 1,433 patients in the Japanese literature. Am J Surg. 1980; 140(5):653. PMID: 6776832
- Malinger G, Werner H, Rodriguez Leonel JC, Rebolledo M, Duque M, Mizyrycki S, Lerman-Sagie T, Herrera M. Prenatal brain imaging in congenital toxoplasmosis. Prenat Diagn. 2011 Jun 27. doi: 10.1002/pd.2795. PMID: 21706510
- Cooper LZ. The history and medical consequences of rubella. Rev Infect Dis. 1985;7 Suppl 1:S2. PMID: 3890105
- 20. Boppana SB, Fowler KB, Vaid Y, Hedlund G, Stagno S, Britt WJ, Pass RF. Neuroradiographic findings in the newborn period and long-term outcome in children with symptomatic congenital cytomegalovirus infection. Pediatrics. 1997; 99(3):409. PMID: 9041297

- 21. Toth C, Harder S, Yager J. Neonatal herpes encephalitis: a case series and review of clinical presentation. Can J Neurol Sci. 2003 Feb;30(1):36-40. PMID: 12619782
- 22. Kimberlin DW. Neonatal herpes simplex infection. Clin Microbiol Rev. 2004;17(1):1. PMID: 14726453
- Rasool MN, Govender S. The skeletal manifestations of congenital syphilis. A review of 197 cases. J Bone Joint Surg Br. 1989; 71(5):752. PMID: 2584243
- 24. Kono T, Hiki T, Kuwashima S, Hashimoto T, Kaji Y. Hypergalactosemia in early infancy: diagnostic strategy with an emphasis on imaging. Pediatr Int. 2009 Apr;51(2):276-82. PMID: 19405932
- 25. Lindblad B, Lindstedt S, Steen G. On the enzymic defects in hereditary tyrosinemia. Proc Natl Acad Sci U S A. 1977; 74(10):4641. PMID: 270706
- 26. Grabowski GA, Andria G, Baldellou A, Campbell PE, Charrow J, Cohen IJ, Harris CM, Kaplan P, Mengel E, Pocovi M, Vellodi A. Pediatric non-neuronopathic Gaucher disease: presentation, diagnosis and assessment. Consensus statements. Eur J Pediatr. 2004;163(2):58. PMID: 14677061
- 27. Guillemot N, Troadec C, de Villemeur TB, Clément A, Fauroux B. Lung disease in Niemann-Pick disease. Pediatr Pulmonol. 2007;42(12):1207. PMID: 17969000
- 28. Hussain SZ, Bloom DA, Tolia V. Caroli's disease diagnosed in a child by MRCP. Clin Imaging. 2000; 24(5):289. PMID: 11331159
- 29. Ward AM, Underwood JC. Alpha1 antitrypsin deficiency and liver disease in childhood: genetic, immunochemical, histological, and ultrastructural diagnosis. J Clin Pathol. 1974 Jun;27(6):467-72. PMID: 4212921
- 30. American Thoracic Society, European Respiratory Society. American Thoracic Society/European Respiratory Society statement: standards for the diagnosis and management of individuals with alpha-1 antitrypsin deficiency. Am J Respir Crit Care Med. 2003; 168(7):818. PMID: 14522813
- 31. Vohra P, Haller C, Emre S, Magid M, Holzman I, Ye MQ, Iofel E, Shneider BL. Neonatal hemochromatosis: the importance of early recognition of liver failure. J Pediatr. 2000; 136(4):537. PMID: 10753255
- 32. Eichinger M, Heussel CP, Kauczor HU, Tiddens H, Puderbach M. Computed tomography and magnetic resonance imaging in cystic fibrosis lung disease. J Magn Reson Imaging. 2010 Dec;32(6):1370-8. doi: 10.1002/jmri.22374. PMID: 21105141
- 33. Bass S, Connon JJ, Ho CS. Biliary tree in cystic fibrosis. Biliary tract abnormalities in cystic fibrosis demonstrated by endoscopic retrograde cholangiography. Gastroenterology. 1983; 84(6):1592. PMID: 6840490

- 34. Cohen L, Lewis C, Arias IM. Pregnancy, oral contraceptives, and chronic familial jaundice with predominantly conjugated hyperbilirubinemia (Dubin-Johnson syndrome). Gastroenterology. 1972; 62(6):1182. PMID: 5050316
- Rubinstein ZJ, Seligsohn U, Modan M, Shani M. Hepatic computerized tomography in the Dubin-Johnson syndrome: increased liver density as a diagnostic aid. Comput Radiol. 1985; 9(5):315. PMID: 4064636
- 36. Fein F, Hermelin B, Becker MC, Felix S, Carbonnel F. Acute recurrent biliary pancreatitis associated with the ABCB4 gene mutation. Gastroenterol Clin Biol. 2007; 31(1):106. PMID: 17273143
- 37. Craig JM, Landing BH. Form of hepatitis in neonatal period simulating biliary atresia. AMA Arch Pathol. 1952; 54(4):321. PMID: 12984938

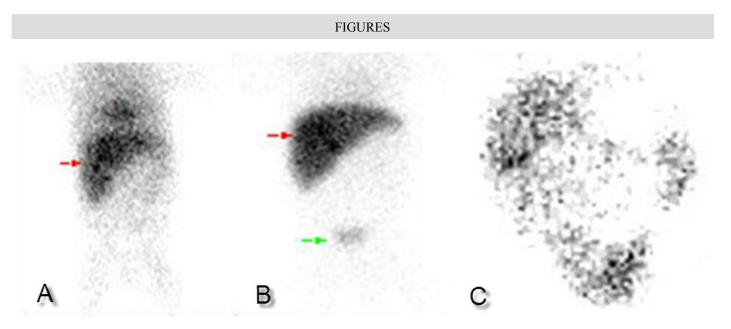

Figure 1: 6-week-old male with nonsyndromic Alagille syndrome. Hepatobiliary scintigraphy obtained following the intravenous administration of 0.2 mCi Tc-99m-mebrofenin. (A) Image obtained 2 minutes after the administration of the radiotracer demonstrates normal appearance of the liver (red arrow) and the heart (red asterisk). (B) At 60 minutes the radiotracer is still in the liver (red arrow). There is no excretion to the bowel. The bladder is visualized (green arrow). (C) Delayed image at 24-hours following the administration of the radiotracer demonstrates visualization of bowel loops.

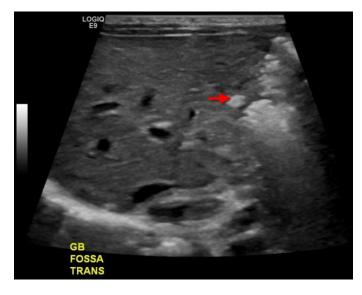

Figure 2: 6-week-old male with nonsyndromic Alagille syndrome. Sonogram of the right upper quadrant of the abdomen performed with multi-frequency probe (GE sector 4-10) demonstrates normal appearance of the liver. The gallbladder not visualized. The gallbladder fossa appears to be empty (red arrow).

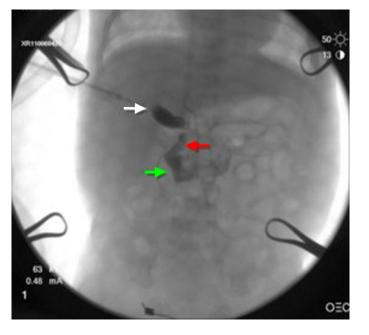

Figure 3: 6-week-old male with nonsyndromic alagille syndrome. Percutaneous cholangiogram performed following with 63 kVp and 0.48 mA and the administration of 8 cc of Omnipaque 350 into the gallbladder demonstrates normal visualization of the gallbladder (white arrow). Common bile duct is visualized (red arrow) with normal drainage of the administered contrast into the duodenum (green arrow).

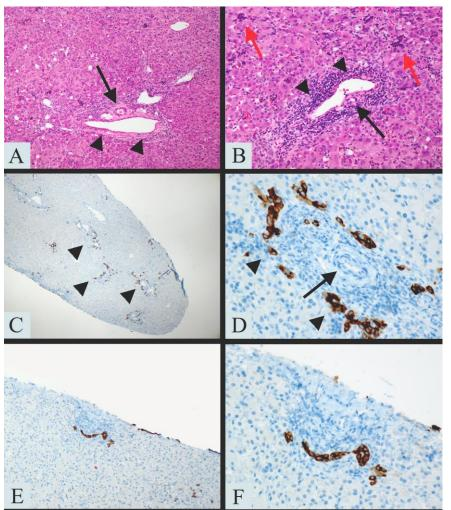

Figure 4: 6-week-old male with nonsyndromic Alagille syndrome. Pathologic appearance. A: Portal tract without an interlobular bile duct. A normal hepatic artery (arrow) and portal vein segment (arrowhead) are identified. H&E x 100. B: Portal area with cuffing of inflammation around the hepatic artery (arrow) and portal vein (arrowheads). Extramedullary hematopoiesis H&E x 200. C: Scanning view of CK 19 immunohistochemical stain (antibody specific for biliary epithelium) demonstrating multiple portal areas with peripherally placed regenerative bile ducts (arrowheads). CK 19 immuno x 40. D: Appearance of a portal triad with hepatic artery segment without a normal bile duct (arrow). Note the peripherally placed regenerative bile ductules stained with CK 19 (arrowhead). CK 19 immuno x 400. E: Scanning view of the solitary portal area with a normal bile duct. CK 19 immuno x 100. F: Portal triad with normal bile duct. CK 19 immuno x 400.

Etiology	Autosomal dominant genetic disease						
	• Mutations in the JAG-1 gene on chromosome 20p12 are responsible for AGS in more than 90						
	percent of patients; others have mutations in NOTCH-2						
Incidence	Approximately 1/100,000 live births						
Gender Ratio	There is equal gender distribution						
Age Predilection	• The majority of patients present before six months of age						
Risk Factors	• Mutation in the Jagged1 (JAG1) or NOTCH2 gene						
Treatment	• Currently no curable treatment exists and medical management depends on diagnosing and treating						
	disease in each affected organ system						
Prognosis	• Predicting prognosis is difficult; however, it is dependent on the severity of liver damage and cardiac						
	complications						
Findings on Imaging	• ERCP: Narrowing of the extrahepatic biliary ducts and uniform narrowing of the intrahepatic ducts						
	with reduced arborization						
	Cholescintigraphy: Delayed visualization of gastrointestinal tract						
	• MR: Peripheral pulmonary stenosis. Structural abnormalities of the liver, with a combination of						
	tumor-like nodules centered on a hypertrophic portal vessel and areas of major atrophy						
	CT: Peripheral pulmonary stenosis; Butterfly vertebrae						
Table 1. Summary tabl	e of syndromic Alagille syndrome						

Table 1: Summary table of syndromic Alagille syndrome

	X-Ray	Cholangio -gram	Chole- scintigraphy	MRCP	ERCP	US	MR	СТ
Syndromic AGS	Butterfly vertebrae	B ²	Delayed visualization of GI tract	Narrowing of the extrahepatic biliary ducts	Narrowing of the extrahepatic biliary ducts and uniform narrowing of the intrahepatic ducts with reduced arborization	Portal hyper- tension	-Peripheral pulmonary stenosis -Structural abnormalities of the liver, with a combination of tumor-like nodules centered on a hypertrophic portal vessel and areas of major atrophy	-Peripheral pulmonary stenosis -Butterfly vertebrae
Nonsyndromic AGS			Delayed visualization of GI tract	Narrowing of the extrahepatic biliary ducts	Narrowing of the extrahepatic biliary ducts and uniform narrowing of the intrahepatic ducts with reduced arborization	Narrowing of the extrahepatic biliary ducts		
Biliary Atresia			Failure of tracer excretion		-Absence of the biliary tree - Opacification of the distal common duct and gallbladder without visualization of the main hepatic duct	-Gallbladder is usually either absent or irregular in shape -"Triangular cord" sign -Absence of common bile duct - Enlargement of the hepatic artery	- gallbladder is usually either absent or irregular in shape - Absence of common bile duct	-gallbladder is usually either absent or irregular in shape -Absence of common bile duct
Choledochal cysts						-Cystic structures in the ducts -Dilated intrahepatic bile ducts -Normal appearing gallbladder		
Toxoplasmosis							-Intracranial calcifications -Hydrocephalus -Cortical atrophy	-Intracranial calcifications - Hydrocephalus -Cortical atrophy
Rubella	-Absent zone of provisional calcification -celery stalk appearance of the metaphysis						-Intracranial calcifications -Hydrocephalus -Cortical atrophy	-Intracranial calcifications -Hydrocephalus -Cortical atrophy

Table 2: Differential table for cholestasis

	X-Ray	MRCP	ERCP	US	MR	СТ
Cytomegalo- virus HSV Syphilis	X-Kay Bilateral, diffuse pneumonitis -Metaphyseal	MRCP	EKCP	Ascites and enlarged liver	-Parenchymal attenuation abnormalities - Parenchymal atrophy - Parenchymal contrast enhancement -Leptomeningeal contrast enhancement -Extra-axial fluid collection -Parenchymal calcification Classic temporal lobe destructive lesions	-Parenchymal attenuation abnormalities - Parenchymal atrophy -Parenchymal atrophy -Parenchymal contrast enhancement -Leptomeningeal contrast enhancement -Extra-axial fluid collection -Parenchymal calcification Classic temporal lobe destructive lesions
	lucent bands -Wimberger's sign -"Sawtooth metaphysis" or Wegener sign -Diaphyseal periostitis with new bone formation -"Moth- eaten" appearance					
Galactosemia				-Fatty liver -Portosystemic shunt vessels		-Fatty liver -Portosystemic shunt vessels
Tyrosinemia	Findings may resemble rickets			Inhomogeneous hyperechogenicity of the liver with nodular pattern	Hepatic multifocal high signal in T2 and Low signal in T1 nodules (cirrhosis)	Hepatic multifocal high or mixed attenuation regenerating nodules (cirrhosis)
Gaucher disease				-Hepato- splenomegaly - Hepatic or splenic fibrosis	-Hepatosplenomegaly -Hepatic or splenic fibrosis	-Hepatosplenomegaly -Hepatic or splenic fibrosis
Niemann- Pick disease	Interstitial lung disease					-Hepatosplenomegaly -Interstitial lung disease
Caroli's disease		Cystic dilation of the large proximal intrahepatic bile ducts with a normal common bile duct	Cystic dilation of the large proximal intrahepatic bile ducts with a normal common bile duct	Cystic dilation of the large proximal intrahepatic bile ducts with a normal common bile duct		
Alpha-1- antitrypsin deficiency	Decreased lung density					-Decreased lung density
Neonatal hemo- chromatosis					Extrahepatic iron	

 Table 2: Differential table for cholestasis (continued 1)

Figiel	et	al.
--------	----	-----

	X-Ray	Cholangio-	Chole-	MRC	ERCP	US	MR	СТ
		gram	scintigraphy	Р				
Cystic fibrosis	-Linear atelectasis -Dilated and thickened airways -Irregular peripheral opacities that may represent mucopurulent plugs				Multiple irregular filling defects throughout the biliary tree		-Linear atelectasis - Dilated and thickened airways -Irregular peripheral opacities that may represent mucopurulent plugs	-Linear atelectasis - Dilated and thickened airways -Irregular peripheral opacities that may represent mucopurulent plugs - Cysts off the bronchial wall
Dubin- Johnson syndrome								-Liver demonstrates higher attenuation
Familial hepatocellular cholestasis						US of the liver and gall bladder is useful in determining biliary tract anatomy and differentiating from extrahepatic causes of cholestasis		
Idiopathic neonatal hepatitis			Normal or delayed tracer excretion					

 Table 2: Differential table for cholestasis (continued 2)

ABBREVIATIONS

AGS- Alagille syndrome

Journal of Radiology Case Reports

- ATT Alpha-1-antitrypsin deficiency
- BA Biliary atresia BRIC - Benign recurrent cholestasis
- CMV Cytomegalic virus
- CNS Central nervous system
- CT Computerized tomography
- ERCP- Endoscopic retrograde cholangiopancreatography
- FAH Fumarylacetoacetate hydrolase
- GD Gaucher disease
- HSV Human simplex virus
- MRCP Magnetic resonance cholangiopancreatography
- MRI Magnetic resonance imaging
- NPD Niemann-Pick disease
- PFIC Progressive familial intrahepatic cholestasis
- US Ultrasound

Online access

This publication is online available at: www.radiologycases.com/index.php/radiologycases/article/view/892

Peer discussion

Discuss this manuscript in our protected discussion forum at: www.radiolopolis.com/forums/JRCR

<u>Interactivity</u>

This publication is available as an interactive article with scroll, window/level, magnify and more features. Available online at www.RadiologyCases.com

Published by EduRad



KEYWORDS

Alagille syndrome; Cholestasis; Biliary ducts