# FDG PET/CT diagnosis of hepatic lymphoma mimicking focal fatty infiltration on CT

Eugene Lin<sup>1\*</sup>, Marie Lee<sup>1</sup>, Nicholas Agoff<sup>2</sup>

1. Department of Radiology, Virginia Mason Medical Center, Seattle, WA, USA

2. Department of Pathology, Virginia Mason Medical Center, Seattle, WA, USA

\* Correspondence: Eugene Lin, MD, Department of Radiology, Virginia Mason Medical Center, 1100 Ninth Avenue, Seattle, WA 98111, USA (Kadecl@vmmc.org)

Radiology Case. 2010 Apr; 4(4):34-37 :: DOI: 10.3941/jrcr.v4i4.374

#### ABSTRACT

Areas of hypoattenuation in the liver which do not have mass effect are typically thought to represent focal fatty infiltration. Rarely, tumors can present without mass effect in the liver. We present a case in which areas of liver hypoattenuation which were initially thought to represent focal fatty infiltration on CT due to lack of mass effect had abnormal uptake on a FDG PET/CT exam; these areas were due to secondary hepatic involvement from non-Hodgkin's lymphoma.

# CASE REPORT

#### CASE REPORT

A 72-year old man presenting with anemia, abdominal pain, and nausea and vomiting underwent a contrast-enhanced computed tomography (CT) of the abdomen and pelvis which demonstrated a short segment of severe small bowel thickening. The patient also had two areas of hypodensity in the liver (Figs. 1,2) which were thought to represent focal fatty infiltration given the lack of mass effect. The CT was followed by а F-18 fluorodeoxyglucose positron emission tomography/computed tomography (FDG PET/CT) exam (Figs 1-3) which demonstrated intense FDG uptake in the small bowel lesion and areas of liver hypodensity. The patient underwent resection of the small bowel lesion which was a large B-cell lymphoma and core biopsy of the liver (Fig. 4) which demonstrated metastatic lymphoma. This case demonstrates that hepatic lymphoma can present without masseffect; this finding has not been well-described. FDG PET/CT can differentiate hepatic tumors without mass-effect from focal fatty infiltration.

#### DISCUSSION

Focal fatty infiltration is a common finding on CT exams. It is typically geographic or ovoid in shape and is notable for lack of mass-effect. Characteristic locations for focal fatty infiltration are adjacent to the falciform ligament, gallbladder fossa, or porta hepatis (1). However, there are multiple other patterns which have been described such as multifocal nodules and perivascular low-attenuation (2,3). Thus, the lack of mass-effect is primary finding which differentiates focal fatty infiltration from hepatic tumors. Contrast-enhancement typically is not helpful in differentiation, as fatty infiltration demonstrates enhancement after contrast (4).

Secondary involvement of the liver in lymphoma is much more common than primary liver lymphoma, which represents only 0.4% of cases of extranodal lymphoma (5). Non-Hodgkin's lymphoma is more likely to have hepatic involvement than Hodgkin's lymphoma. Diffuse subtypes are more likely to infiltrate the liver compared to nodular histologies (5). Secondary hepatic lymphoma is relatively common and often subclinical. In two reports, the incidence of liver involvement was 26% (6) and 40% (7), and many patients had no biochemical or clinical evidence of liver involvement before biopsy. www.RadiologyCases.com

Hepatic lymphoma does not have a specific appearance on computed tomography exams. The lesions have been hypoattenuating in all reported cases, and in a minority of cases have demonstrated a thin enhancing rim (8-10). Primary hepatic lymphoma often presents as a single lesion, or multiple lesions simulating metastatic disease (8). Secondary hepatic lymphoma has a wider range of appearances, it may appear as multiple or diffusely infiltrating lesions, but is unlikely to appear as a solitary lesion (8). Hepatic lymphoma would typically not be confused with focal fatty infiltration as it has mass-effect. Non-Hodgkin lymphoma presenting as intrahepatic periportal low attenuation has been described (11), but this report mass-effect was also noted with compression of the adjacent bile ducts. There has been one report (12) of two cases of lymphoma with undisturbed extension of vessels through the lesion. In this report, other malignancies which resulted in this finding were metastatic melanoma and metastatic adenocarcinoma. In other parenchymal organs, lymphoma may have relatively little mass-effect. Pancreatic lymphoma, unlike adenocarcinoma, is not typically associated with ductal obstruction (13). Lymphoma can infiltrate the renal sinus but cause only minimal hydronephrosis (14). Bowel lymphoma may not narrow the lumen, and in some cases the bowel can be aneurysmally dilated (15).

FDG PET/CT is well-established for staging, prognosis, and therapy follow-up in patients with Hodgkin's and aggressive non-Hodgkin lymphoma (16.17). In non-Hodgkin lymphoma, FDG uptake varies depending upon histologic type (18), but the common diffuse B-cell lymphomas typically have substantial FDG uptake. Follicular and mantle cell lymphomas also have substantial uptake, but in one study FDG PET only detected disease in 67% of marginal zone lymphomas and 40% of peripheral T-cell lymphomas (18). FDG uptake in hepatic lymphoma has been welldescribed (19-23). FDG uptake in focal fatty infiltration has not been described, and the FDG uptake in this case would not be consistent with focal fatty infiltration. In this case, the FDG PET/CT abnormalities lead to the biopsy of liver lesions were previously thought to represent focal fatty infiltration. MRI was not performed in this case. Although MRI has not been specifically described in differentiating hepatic lymphoma in fatty infiltration, it would likely have been helpful in this case as chemical shift MRI can differentiate focal fatty infiltration of the liver from metastatic disease (24). Interpreters of FDG PET/CT and CT should be aware of the potential presentation of hepatic lymphoma without mass-effect.

### **TEACHING POINT**

Hepatic lymphoma can present without mass-effect and mimic focal fatty infiltration on CT exams. However, hepatic involvement in patients with lymphoma can be diagnosed by PET/CT despite a benign CT appearance.

#### REFERENCES

- 1. Kammen BF, Pacharn P, Thoeni RF, et al. Focal fatty infiltration of the liver: Analysis of prevalence and CT findings in children and young adults. AJR Am J Roentgenol. 2001;177:1035-39.
- Kroncke TJ, Taupitz M, Kivelitz D et al. Multifocal nodular fatty infiltration of the liver mimicking metastatic disease on CT: imaging findings and diagnosis using MR imaging. Eur Radiol. 2000;10(7):1095-100.
- 3. Hamer OW, Aguiree DA, Casola G, Sirlin CB. Imaging features of perivascular fatty infiltration of the liver: initial observations. Radiology. 2005;237(1):159-69.
- 4. Alpern MB, Lawson TL, Foley WD, et al. Focal hepatic masses and fatty infiltration detected by enhanced dynamic CT. Radiology 1986;158(1):45-9.
- 5. Salmon JS, Thompson MA, Arildsen RC, Greer JP. Non-Hodgkin's lymphoma involving the liver: Clinical and therapeutic considerations. Clinical Lymphoma Myeloma 2006;6(4):273-80.
- 6. Castellani R, Bonadonna G, Spinelli P, et al. Sequential pathologic staging of untreated non-Hodgkin's lymphomas by laparoscopy and laparotomy combined with marrow biopsy. Cancer 1977; 40:2322-8.
- 7. Bagley CM, Thomas LB, Johnson RE et al. Diagnosis of liver involvement by lymphoma: results of 96 consecutive peritoneoscopies. Cancer 1973;31:840-7.
- 8. Gazelle GS, Lee MJ, Hahn PF et al. US, CT and MRI of primary and secondary liver lymphoma. J Comput Asst Tomogr. 1994;18(3):412-5.
- 9. Maher MM, McDermott SR, Fenlon HM, et al. Imaging of primary non-Hodgkin's lymphoma of the liver. Clin Radiol. 2001;56(4):295-301.
- Rizzi EB, Schinina V, Cristofaro M, et al. Non-hodgkin's lymphoma of the liver in patients with AIDS: sonographic, CT and MRI findings. J Clin Ultrasound. 2001;29(3):125-9.
- 11. Coakley FV, O'Reilly EM, Schwartz LH, et al. Non-Hodgkin lymphoma as a cause of intrahepatic periportal low attenuation on CT. J Comput Assist Tomogr. 1997;21(5):726-8.
- Apicella PL, Mirowitz SA, Weinreb JC. Extension of vessels through hepatic neoplasms: MR and CT findings. Radiology. 1994;191(1):135-6.
- 13. Merkle EM, Bender GN, Brambs HJ. Imaging findings in pancreatic lymphoma: differential aspects. AJR Am J Roentgenol. 2000;174(3):671-5.
- 14. Sheth S, Ali A, Fishman E. Imaging of renal lymphoma: Patterns of disease with pathologic correlation. Radiographics 2006; 26:1151-1168.
- 15. Smith C, Kubicka RA, Thomas CR. Non-Hodgkin lymphoma of the gastrointestinal tract. Radiographics 1992;12:887-99.
- 16. Cheson BD. Staging and evaluation of the patient with lymphoma. Hematol Oncol North Am. 2008;22(5):825-37.
- 17. Podoloff DA, Ball DW, Ben-Josef E, et al. NCCN task force: clinical utility of PET in a variety of tumor types. J Natl Compr Canc Netw. 2009;7 Suppl 2:S1-26.
- 18. Elstrom R, Guan L, Baker G et al. Utility of FDG-PET scanning in lymphoma by WHO classification. Blood 2003;101(10):3875-6.
- 19. Gota VS, Purandare NC, Gurjal S et al. Positron emission tomography/computerized tomography evaluation of

www.RadiologyCases.com

primary Hodgkin's disease of the liver. Indian J Cancer. 2009;46(3):237-9.

- 20. Chan WKS. Positron emission tomography/computed tomography in the diagnosis of multifocal primary hepatic lymphoma. J Clin Oncol. 2008;26(33):5479-80.
- 21. De Renzo A, Perna F, Persico M, et al. 18Ffluorodeoxyglucose positron emission tomography/computed tomography in the evaluation of early response in a primary hepatic lymphoma. Br J Haematol. 2006;133(6):580.
- 22. Basu S, Nair N. Unusually elevated liver radioactivity on F-18 FDG PET in Hodgkin's diease: hepatic "superscan". Clin Nucl Med. 2004;29(10):626-8.
- 23. Bangerter M, Moog F, Griesshammer M, et al. Usefulness of FDG-PET in diagnosing primary lymphoma of the liver. Int J Hematol. 1997;66(4):517-20.
- 24. Kemper J, Jung G, Poll LW, et al. CT and MRI findings of multifocal hepatic steatosis mimicking malignancy. Abdom Imaging 2002;27(6):708-10.

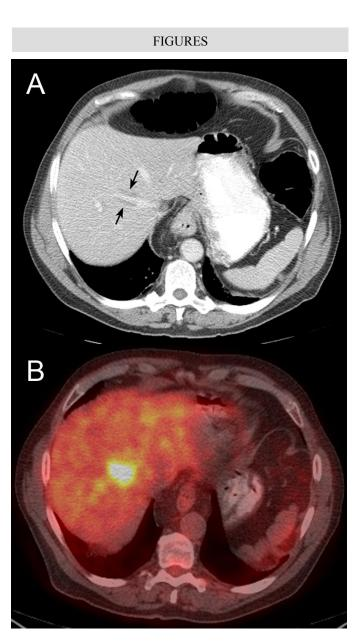

**Figure 1 (bottom left):** 72-year old man with hepatic lymphoma mimicking focal fatty infiltration on CT. (A) Contrast-enhanced CT (General Electric Lightspeed VCT, kVp 120, mAs 433, 5 mm slice reconstruction) performed with 125 cc of Isovue-370 intravenous contrast demonstrates linear hypodensity (arrows) surrounding the middle hepatic vein. There is no mass-effect upon the vein. This was thought to represent focal fatty infiltration given the lack of mass-effect. However an axial fused image from a PET/CT (B) performed with 19.1 mCi of F-18 FDG imaged 60 minutes after injection demonstrates intense FDG uptake at this site.

**Figure 2 (bottom right):** 72 year-old man with hepatic lymphoma mimicking focal fatty infiltration on CT. (A) Contrast-enhanced CT (General Electric Lightspeed VCT, kVp 120, mAs 433, 5 mm slice reconstruction) performed with 125 cc of Isovue-370 intravenous contrast demonstrates a geographic area of hypodensity in the inferior right liver. There is no mass-effect despite the relatively large size of the lesion. This was also thought to represent focal fatty infiltration. (B) Axial fused image from the PET/CT demonstrates intense FDG uptake in this area.

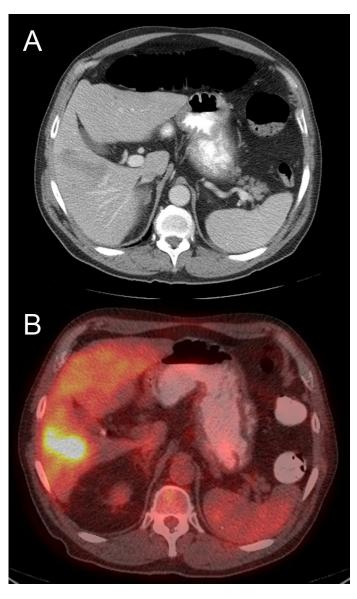

www.RadiologyCases.com

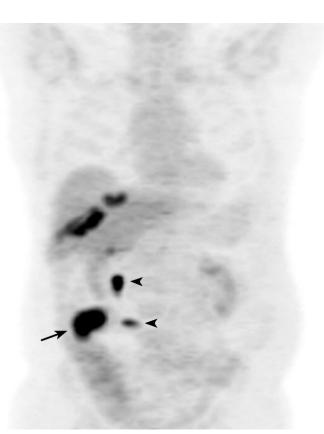

#### ABBREVIATIONS

mCi = milliCurie PET = positron emission tomography CT = computed tomography FDG = fluorodeoxyglucose

#### **KEYWORDS**

Liver, Lymphoma, Positron Emission Tomography, PET

## **Online access**

This publication is online available at: www.radiologycases.com/index.php/radiologycases/article/view/374

# <u>Interactivity</u>

This publication is available as an interactive article with scroll, window/level, magnify and more features. Available online at www.RadiologyCases.com

Published by EduRad

www.EduRad.org

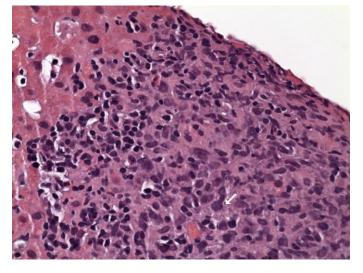

Figure 3: 72 year-old man with hepatic lymphoma mimicking focal fatty infiltration on CT. Multiple intensity projection

image from a FDG PET/CT scan performed with 19.1 mCi of

F-18 FDG imaged 60 minutes after injection (same study as

Figures 1,2) demonstrates intense uptake in the primary small

bowel lymphoma (arrow) and in nodal (arrowheads) and liver

**Figure 4:** 72 year old man with hepatic lymphoma mimicking focal fatty infiltration on CT. Liver core biopsy specimen. Liver extensively infiltrated by diffuse large B-cell lymphoma. Normal liver parenchyma is in the upper left corner along with small lymphocytes at the interface. The lymphoma is composed of large cells with angulated nuclei (arrow) which almost completely replaces the liver parenchyma in this section. (400x, H&E stain).

Radiology Case. 2010 Apr; 4(4):34-37

metastases.