Journal of Radiology Case Reports

Fascioliasis: A challenging differential diagnosis for radiologists

Ourania Preza^{1*}, Ioanna Klapa¹, Aristotelis Tsiakalos², Demosthenes D Cokkinos³, Achilleas Chatziioannou¹

1. Department of Radiology, National and Kapodistrian University of Athens, Aretaieion Hospital, Athens, Greece

2. 3rd Department of Internal Medicine, Medical School, National and Kapodistrian University of Athens, Athens, Greece

3. Department of Radiology, Evangelismos Hospital, Athens, Greece

* Correspondence: Ourania Preza, National and Kapodistrian University of Athens, Aretaieion Hospital, 76, Vassilisis-Sofias Ave., 11528 Athens, Greece

(🔀 prezarania10@ gmail.com)

Radiology Case. 2019 Jan; 13(1):11-16 :: DOI: 10.3941/jrcr.v13i1.3451

ABSTRACT

We report a case of a 39 year old male who presented with nausea and right upper quadrant pain. Marked eosinophilia and a hypoechoic liver lesion on ultrasound were identified. The differential diagnosis included neoplasms, infectious diseases and hepatic abscess. Indirect hemagglutination test using purified adult Fasciola hepatica f1Ag confirmed serologic diagnosis of fascioliasis. Radiologists should keep in mind the importance of correlating imaging, clinical and laboratory findings in order to reach the correct diagnosis.

CASE REPORT

CASE REPORT

A 39 year old Caucasian male presented with nausea and pain in the right upper quadrant of the abdomen radiating to the right shoulder. The patient's history was unremarkable and negative for recent drug use and allergies. He recalled a recent holiday trip to a mountainous area in southern Greece. Clinical examination revealed positive Murphy's sign and mild tenderness in the upper abdomen. Blood count showed remarkable eosinophilia with normal values of the rest series. Hematocrit 48.1% (normal value 39-52), white blood cell count 9.1 K/ml (4.0-9.5), neutrophils 54.5% (40-75), lymphocytes 27.7% (20-40), monocytes 7.5% (2-10), eosinophils 10% (1-6), basophils 1.8% (0-2). Liver function tests were normal. Laboratory investigations included albumin 4.6 gr/dl (3.4-5.0), total bilirubin 0.82 mg/dl (0.10-1.10), alkaline phosphatase 70 U/l (39-117), total protein 6.94 g/dl (6.4-8.7), alanine aminotransferase 17 U/l (5-43), aspartate aminotransferase 20 U/l (<32U/l). Tumor serum markers were

also negative, alpha-fetoprotein 2.6 ng/ml (<10) and carcinoembryonic antigen 1.6 ng/ml (<5).

Imaging Findings

An abdominal ultrasound (US) was performed and showed a 4.3 cm hypoechoic lesion in the right lobe of the liver with ill-defined margins and without vascularity on Doppler ultrasound (fig. 1). Subsequently, a computed tomography (CT) scan was ordered, which confirmed the finding and revealed a 4.2 x 3 cm hypodense region, probably consisting of small clustered lesions in liver segments V and VI with mild contrast enhancement (fig. 2). Normal enhancing liver tissue is seen within the lesion.

There were no obvious signs of biliary or vascular invasion. The CT imaging characteristics of the lesion were non-specific, therefore magnetic resonance imaging (MRI) and positron emission tomography (PET) were performed for further evaluation of the lesion. MRI revealed clustered lesions Gastrointestinal Radiology:

in liver segment V with a maximum diameter of 2.7 cm, with low signal intensity on T1W and high signal intensity on T2W images, with peripheral enhancement after contrast administration and restricted diffusion (fig. 3-5). Mild perifocal oedema and transient hepatic attenuation difference (THAD) were also depicted. These findings suggested liver abscesses as the most probable diagnosis, although the possibility of cholangiocarcinoma or an infectious disease could not be excluded. Whole body FDG PET CT depicted the lesion in the right hepatic lobe with increased uptake of 18F-FDG (maxSUV 4.1) (fig. 6).

Management

With a differential diagnosis of an infectious disease based on eosinophilia and history of holiday trip, indirect hemagglutination test (IHAT) for Leishmania, Lamblia guardia and Amebiasis were negative. A specific IHAT using purified adult Fasciola hepatica f1Ag (Laboratoires Fumuze Diagnostic) was used for serologic diagnosis. The result was positive at 1/2560 (normal <1/160). Drug therapy with triclabendazole was administered to the patient.

Follow-up

The medication was well tolerated and a month later the levels of eosinophils were normalized.

DISCUSSION

Etiology & Demographics:

Fascioliasis is a trematode infection caused by two species of hepatic flukes, Fasciola hepatica or Fasciola gigantica. Fasciola hepatica is a parasite that infects mainly the liver of various mammals, including humans. Although extremely rare in Western Europe, it is often observed in developing countries. Infection is endemic in Central and South America, as well as across Europe and Asia. Humans are infected as incidental hosts by drinking contaminated water, eating freshwater plants (lettuce, mint, parsley) grown in sheep raising areas or by consuming contaminated raw animal's liver.

Clinical Findings & Course of the disease:

The disease is divided in two different periods: the first period, extending from 3 to 11 weeks after infection, when the parasites migrate in the liver parenchyma, is known as the hepatic phase. It may present as acute illness characterized by fever, right upper quadrant pain, hepatomegaly, anorexia, nausea, vomiting and myalgia. The second period, when the parasites invade the biliary tract, is known as the biliary phase and may present as chronic disease, mainly consisting of epigastric and right upper quadrant pain, hepatomegaly, malaise, waisting and jaundice. In rare cases, fascioliasis may involve other organs and present as an ectopic disease involving the skin, lung, heart, brain, gastrointestinal tract and the eye. Extra-hepatic symptoms such as pleural effusion, pericarditis, cardiac conduction abnormalities and neurologic symptoms may also occur and are likely related to immunologic or allergic mechanism. Peripheral eosinophilia is almost always present [1-4]. We report a case of a hepatic

Radiology Case. 2019 Jan; 13(1):11-16

mass that was initially thought to represent a liver abscess or even a cholangiocarcinoma.

Imaging Findings:

US findings in the early phase include focal hypoechoic or hyperechoic lesions and, less commonly, diffuse involvement of the liver. Ductal ectasia and wall thickening may be observed after eight weeks. Occasionally, US can demonstrate mobile fluke in the dilated bile ducts and gallbladder [3-5]. CT findings of hepatic fascioliasis include multiple small, round or oval clustered hypodense lesions with peripheral contrast enhancement, as in our case. In addition, CT may demonstrate subcapsular, low attenuation hepatic lesions. As the disease progresses to affect the biliary tree, CT demonstrates dilated biliary ducts with periportal tracking. Worms can rarely be observed in the bile ducts [5, 6]. MRI can also be used to establish liver parenchymal involvement. On T2W images the penetrating area of the parasite can be demonstrated as capsular hyperintensity. Parenchymal clustered lesions with low signal intensity on T1W and high signal intensity on T2W, with peripheral enhancement after contrast administration [7], as in our case. PET CT may show a lesion with increased 18F-FDG uptake, however it is not a mandatory examination for the diagnosis of fascioliasis.

Treatment & Prognosis:

Orally administered anthelmintic drugs are used to treat fascioliasis, with triclabendazole and bithionol being the most common ones. If patients do not respond to conservative therapy, ERCP and flushing of the biliary system has proved to be a successful alternative option.

Differential Diagnosis:

Because of the low incidence of Fasciola hepatica infection in Western Europe, as well as its vague clinical presentation and overlapping imaging findings, diagnosis poses a challenge. Key points to consider are patients' history of visiting endemic regions or consuming specific products such as flatworm infests. Eosinophilia in the peripheral blood count can always raise the suspicion of a parasitic infection in the differential diagnosis. More specifically, when this disease is suspected, diagnosis can be established by direct parasitological techniques, such as identification of eggs in stool or bile aspirates, by serological examination (ELISA, complement fixation, immunofluorescence assays), in combination with biochemical markers (elevated serum aspartate aminotransferase, alanine aminotransferase and lactate dehydrogenase) [7-8]. Imaging findings are not specific because of overlapping with cholangiocarcinoma and hepatic abscess but they are very important in order to narrow the differential diagnosis. Cholangiocarcinoma presents also as a subcapsular lesion of low attenuation on CT and high T2 signal on MRI with peripheral contrast enhancement but, in contrast to Fasciola, it shows gradual enhancement centrally. On US it appears as an homogeneous mass of intermediate echogenicity with a peripheral hypoechoic halo of compressed liver tissue. As far as hepatic abscess is concerned, it is also a hypoattenuating mass with peripheral enhancement on CT with or without gas bubbles and low T1 signal on MRI with restricted diffusion, enhancement of the capsule and perilesional oedema. Low signal centrally or heterogeneous on Journal of Radiology Case Reports

T1W images and high signal on T2W images with perilesional edema and enhancement of the capsule.

TEACHING POINT

Fascioliasis is an uncommon disease in Western Europe and radiologists should be aware of this condition and help the clinicians to conclude to the right diagnosis. They have to keep in mind Fascioliasis when certain imaging findings such as multiple small, round or oval clustered hypodense, peripherally enhancing lesions are combined with clinical and laboratory findings (such as eosinophilia) indicative of an infectious disease.

REFERENCES

1. Van Beers B, Pringot J, Geubel A, Trigaux JP, Bigaignon G, Dooms G. Hepatobiliary fascioliasis: noninvasive imaging findings. Radiology 1990; 174(3 Pt 1): 809-810. PMID: 2406786.

2. Aroonroch R, Worawichawong S, Nitiyanant P, Kanchanapitak A, Bunyaratvej S. Hepatic Fascioliasis due to Fasciola hepatica: A Two-Case Report. J Med Assoc Thai 2006; 89 (10): 1770-1774. PMID: 17128857.

3. Maeda T, Yamada H, Akao N, Iga M, Endo T, Koibuchi T, Nakamura T, Odawara T, Iwamoto A, Fujii T. Unusual Radiological Findings of Fasciola Hepatica Infection with Huge Cystic and Multilocular Lesions. Intern Med 2007; 47(5): 449-452. PMID: 18310981.

4. Dülger AC, Küçükoğlu ME, Yılmaz H, Avcu S, Kemik Ö, Bartın MK. Acut Cholangitis and Hepatitis Caused By Fasciola Hepatica: A Case Report. Van Tıp Dergisi 2010; 17(2): 50-53.

5. Yilmaz B, Köklü S, Gedikoglu G, Avcu S, Kemik Ö, Kadir Bartın MK. Case Report: Hepatic Mass Caused by Fasciola Hepatica: A Tricky Differential Diagnosis. Am J Trop Med Hyg 2013: 89(6): 1212–1213. PMID: 24080633.

6. Losada H, Hirsch M, Guzmán P, Fonseca F, Hofmann E, Alanís M. Fascioliasis simulating an intrahepatic cholangiocarcinoma-Case report with imaging and pathology correlation. HepatoBiliary Surg Nutr 2015; 4(1): E1-E7. PMID: 25713810.

7. Patel NU, Bang TJ, Dodd GD 3rd. CT findings of human Fasciola hepatica infection: case reports and review of the literature. Clinical Imaging 2016; 40: 251–255. PMID: 26995582.

8. Lin D, Wang X, Wang Z, Wei Li, Zang Y, Li N. Diagnosis and management of hepatic fascioliasis mimicking intrahepatic cholangiocarcinoma: a case report. Int J Clin Exp Med 2017; 10(1):1385-1392.

FIGURES

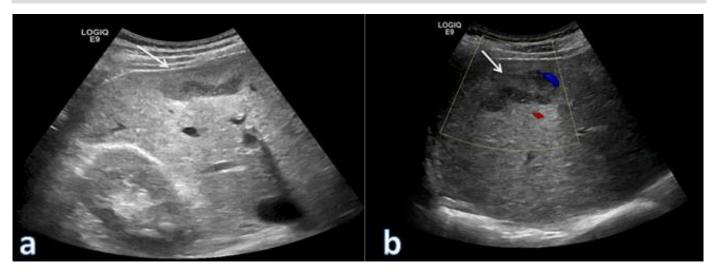

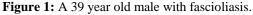

Technique: Ultrasound performed on GE LOGIC E9 with a 4C-RS transducer at a frequency of 4.0 MHz. Findings: a) A sagittal gray scale ultrasound demonstrates a 4.3 cm ill defined hypoechoic lesion in the periphery of the liver. b) A sagittal Doppler ultrasound demonstrates the lesion without vascularity.

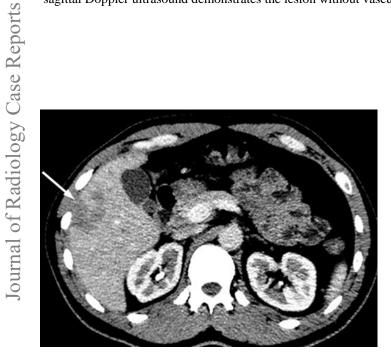

Figure 2: A 39 year old male with fascioliasis. Technique: (Philips, Briliance 64) Abdomen CT scan with intravenous injection of contrast material 95 ml XenetixTM

(iobitridol) (120 Kvp, 17 mAs, 3 mm slice thickness). Findings: An axial abdomen CT scan with intravenous injection of contrast material (portal venous phase) demonstrates a 4.2×3 cm ill-defined hypodense lesion (arrow) in the periphery of the liver with mild enhancement. Normal enhancing liver tissue is seen within the lesion.

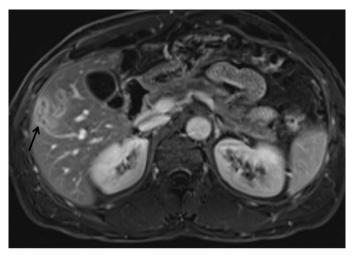

Figure 3: A 39 year old male with fascioliasis.

Technique: (Siemens Magnetom Skyra 3 Tesla) MRI T1W fat supressed axial with intravenous injection of contrast material 20 ml DotaremTM (Gadoteric acid) (TE = 1900 ms, TR= 3900 ms; 5.1 mm slice thickness).

Findings: An axial fat supressed T1 weighted image after contrast administration reveals clustered lesions with a maximum diameter of 2.7 cm and peripheral enhancement (arrow).

Gastrointestinal Radiology:

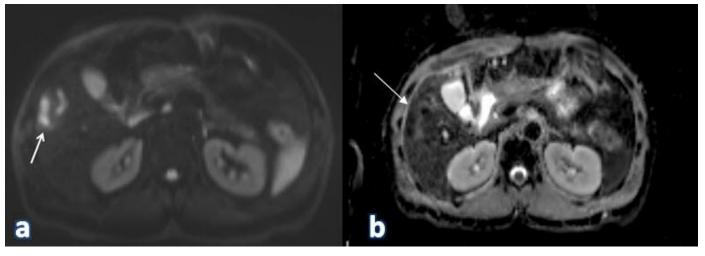

Figure 4: A 39 year old male with fascioliasis.

Technique: (Siemens Magnetom Skyra 3 Tesla) MRI a) DWI axial and b) ADC map (TR 4600 ms, TE 60 ms; 7.0/1.4 slice thickness).

Findings: a) Diffusion Weighted Imaging (DWI) and b) ADC map of the upper abdomen show restricted diffusion of the lesion (arrow).

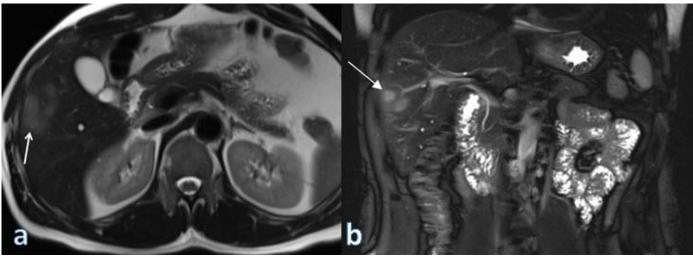

Figure 5: A 39 year old male with fascioliasis.

Technique: (Siemens Magnetom Skyra 3 Tesla) MRI T2W a) axial and b) coronal (TR 900 ms, TE 97 ms; 7.0/1.4 slice thickness).

Findings: a) Axial and b) coronal T2 weighted images of the upper abdomen reveal mild high signal intensity of the lesion with mild perifocal oedema (arrow).

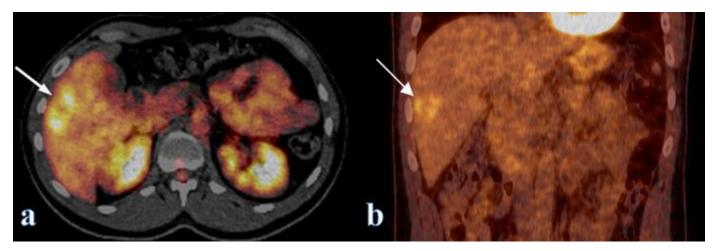

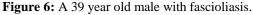

Technique: PET CT image acquisition one hour after injection of 365 MBq (9.8 mCi) 18F-FDG.

Findings: a) Axial and b) coronal 18F-FDG PET CT images show increased uptake (SUVmax 4.1) in the lesion (arrow).

www.RadiologyCases.com

Journal of Radiology Case Reports

Etiology	Trematode infection caused by two species of hepatic flukes (Fasciola hepatica or Fasciola gigantica)			
Incidence	Endemic in Central and South America			
	Extremely rare in Western Europe			
Course of the	First period: parasites migrate in the liver parenchyma			
disease	Second period: parasites invade the biliary tract			
Clinical findings	Fever, right upper quadrant pain, hepatomegaly, anorexia, nausea, vomiting and myalgia			
-	Extrahepatic: pleural effusion, pericarditis, cardiac conduction abnormalities and neurologic symptoms			
Findings on	US: focal hypoechoic or hyperechoic lesions			
imaging	CT: multiple small, round or oval clustered hypodense lesions			
	MRI: clustered lesions with mild hyperintensity on T2W and hypointensity on T1W images			
Risk factors	Contaminated water, freshwater plants			
Treatment	Anthelmintic drugs (triclabendazole and bithionol)			
Prognosis	Good response to conservative therapy, otherwise ERCP and flushing of the biliary system			
Age predilection	none			
Gender ratio	1/1			

Table 1: Summary table of Fascioliasis.

Differential Diagnosis	US	СТ	MRI
Fascioliasis	Focal hypoechoic or	Multiple small, round or oval	Parenchymal clustered lesions
	hyperechoic lesions, ductal	clustered hypodense lesions	with mild low signal intensity
	ectasia and wall thickening	with peripheral contrast	onT1W and high signal intensity
		enhancement, mainly	on T2W, with peripheral
		subcapsular	enhancement after contrast
			administration
Cholangiocarcinoma	Homogeneous mass of	Homogeneously hypointense	High signal intensity on T2W
	intermediate echogenicity with	on non-contrast scans, with	images, with heterogeneous
	a peripheral hypoechoic halo of	heterogeneous minor	minor peripheral enhancement
	compressed liver tissue	peripheral enhancement and	and gradual central enhancement
		gradual central enhancement	
Hepatic abscess	Poorly demarcated with a	Peripherally enhancing,	Low signal centrally or
	variable appearance, ranging	centrally hypoattenuating	heterogeneous on T1W images
	from predominantly hypoechoic	lesions, may appear solid or	and high signal on T2W images
	(with some internal echoes) to	contain gas	with perilesional edema,
	hyperechoic with or without gas		restricted diffusion and
	bubbles		enhancement of the capsule

 Table 2: Differential diagnoses table of Fascioliasis.

ABBREVIATIONS

ADC: Apparent Diffusion Coefficient CT: Computed Tomography DWI: Diffusion Weighted Imaging ELISA: Enzyme-linked Immunosorbent Assay ERCP: Endoscopic Retrograde Cholangio-Pancreatography FDG PET: Fludeoxyglucose Positron Emission Tomography IHAT: indirect hemagglutination test MRI: Magnetic Resonance Imaging THAD: Transient Hepatic Attenuation Difference US: Ultrasound

KEYWORDS

Fasciola; Abdominal CT; Abdominal MRI; Fascioliasis; Eosinophilia; Parasite; Liver

<u>Online access</u>

This publication is online available at: www.radiologycases.com/index.php/radiologycases/article/view/3451

Peer discussion

Discuss this manuscript in our protected discussion forum at: www.radiolopolis.com/forums/JRCR

Interactivity

This publication is available as an interactive article with scroll, window/level, magnify and more features. Available online at www.RadiologyCases.com

Published by EduRad