Oncocytoma: A Differential Consideration for an Incidentally Detected FDG-Avid Renal Mass on PET/CT

Christopher J Smith¹, Mindy X Wang¹, Michael Feely², Brandon Otto³, Joseph R Grajo^{1*}

- 1. Department of Radiology, UF Health Shands Hospital, Gainesville, FL, USA
- 2. Department of Pathology, UF Health Shands Hospital, Gainesville, FL, USA
- 3. Department of Urology, UF Health Shands Hospital, Gainesville, FL, USA
- * Correspondence: Joseph R. Grajo, Department of Radiology, UF Health Shands Hospital, Gainesville, 1600 SW Archer Rd, Gainesville, FL, 32608, USA

 [State of the content of Radiology, UF Health Shands Hospital, Gainesville, 1600 SW Archer Rd, Gainesville, FL, 32608, USA

 [State of the content of Radiology, UF Health Shands Hospital, Gainesville, 1600 SW Archer Rd, Gainesville, FL, 32608, USA

 [State of the content of the c

Radiology Case. 2017 May; 11(5):27-33 :: DOI: 10.3941/jrcr.v11i5.3117

ABSTRACT

Renal oncocytoma is a benign renal neoplasm that is often discovered incidentally and closely mimics renal cell carcinoma on common imaging modalities such as computed tomography (CT) and magnetic resonance imaging (MRI). Due to the inability to reliably distinguish between these benign and malignant lesions with imaging, both are typically treated as if they are malignant. Hypermetabolic activity of renal oncocytomas is not frequently encountered because positron emission tomography (PET) is not a standard modality for imaging primary renal tumors. We present a case of a 65 year-old female with a history of thyroid cancer who had an incidentally discovered hypermetabolic renal mass on surveillance PET-CT imaging. Due to the concern for a primary renal malignancy or metastatic disease, the mass was resected and proven to be an oncocytoma on pathologic review.

CASE REPORT

CASE REPORT

A 65 year-old African-American female with a past medical history of papillary thyroid cancer status post total thyroidectomy and oral radioactive iodine therapy 8 months prior presented after a 7 cm mass was found incidentally in the upper pole on the left kidney on a surveillance F¹⁸-FDG positron emission tomography - computed tomography (PET/CT) scan. The mass demonstrated increased FDG uptake with a standard uptake value (SUV) maximum of 4.4 (Figure 1).

A multiphase CT with intravenous contrast demonstrated a $7.0 \times 6.5 \times 6.7$ cm exophytic mass arising from the anterior cortex of the upper pole of the left kidney. This solid mass

showed heterogeneous arterial enhancement with washout on nephrographic and excretory phase imaging (Figure 2). There was no lymphadenopathy, direct extension into nearby organs, or renal vein involvement. The case was presented at multidisciplinary tumor board. The consensus was that the hypermetabolic renal mass was likely a primary renal neoplasm rather than metastatic thyroid cancer. A decision was made to proceed with surgical management of the lesion.

Laparoscopic left radical nephrectomy was performed via a midline infraumbilical incision. Once isolated, the left renal tumor was entrapped within a 15 mm laparoscopic entrapment sack and extracted through the midline incision. The left renal mass was completely resected without complication. The www.RadiologyCases.com

patient recovered well without significant postoperative morbidity.

Histologically, the tumor showed occasional tubules and nests of cells with abundant eosinophilic, granular cytoplasm and prominent central nucleoli embedded in a hypocellular hyalinized stroma (Figure 3), all consistent with an oncocytoma rather than a malignant renal cell carcinoma.

DISCUSSION

Etiology & Demographics:

Renal oncocytomas represent a subset of tumors called "oncocytic renal neoplasms." Oncocytoma is a relatively uncommon benign oncocytic neoplasm of epithelial origin, accounting for approximately 5% of all solid renal tumors [1]. They are discovered incidentally in 60% of patients [1]. Renal oncocytomas have a 2-3:1 male to female predilection and most commonly present in the sixth to seventh decades of life [2].

Clinical & Imaging Findings:

Journal of Radiology Case Reports

Although patients are usually asymptomatic, hematuria, flank pain, and a palpable mass are the most common clinical manifestations of patients presenting with symptoms from an oncocytoma [1]. Cases have been reported measuring up to 27 cm in greatest dimension [3]. As in our case, renal oncocytomas are usually diagnosed after biopsy or resection, as these benign lesions cannot be reliably distinguished from renal cell carcinomas (RCC) on imaging alone [4]. Previous studies have elucidated specific characteristics that may help differentiate oncocytoma from renal cell carcinoma on CT. Bird et al. showed that oncocytoma had the highest mean enhancement change in arterial, venous and delayed phase images and differed significantly when comparing with renal cell carcinoma [5]. Pano et al. reported that parameters such as lesion size larger than 4 cm, lesion enhancement in the excretory phase in relation to the unenhanced phase, and a heterogeneous enhancement pattern can help differentiate oncocytoma from renal cell carcinoma [6]. Choi et al. concluded that a central stellate scar and higher mean Hounsfield unit values in the nephrogenic phase were highly predictive of renal oncocytoma [7]. Similarly, Wu et al. reported that a stellate scar, spoke-wheel-like enhancement, and segmental enhancement inversion were common features of renal oncocytoma, which can help differentiate it from chromophobe renal cell carcinoma [8]. Recently, Dhyani et al. reported that an Aorta-Lesion-Attenuation-Difference of less than 25 in addition to the presence of a central scar and lack of calcifications were significant indicators of oncocytoma compared to chromophobe renal cell carcinoma [9]. Despite these promising studies, histopathology remains the gold standard for distinguishing oncocytoma from renal cell carcinoma because certain imaging characteristics are difficult to reproduce. For example, some case series show that only a minority of oncocytomas demonstrate the classic central

stellate scar, such as the study by Choudhary et al. in which 78.6% of oncocytomas in their cohort did not show a scar on CT or pathologically [10].

The use of PET/CT is not routinely performed in the workup of benign and malignant renal masses. The PET/CT was performed in this case as surveillance imaging for the patient's papillary thyroid cancer. Renal cell carcinomas typically demonstrate variable levels of FDG uptake ranging from similar to background renal parenchyma to marked uptake [11]. In general, benign neoplasms do not demonstrate increased FDG uptake. However, a few FDG-avid renal oncocytomas have been reported in the literature [1, 12].

The diagnosis is typically confirmed by histologic review of the tissue [14]. The hallmark of oncocytic cells is abundant eosinophilic cytoplasm [2]. While there are no biomarkers used to diagnose renal oncocytoma pre-operatively, there are useful biomarkers such as CK7 that can be used to distinguish renal oncocytoma and chromophobe renal cell carcinoma on resection specimens. Use of other markers such as HNF1 β and S100A1 have also been reported, although these are not used in routine pathology clinical practice [14].

Differential Diagnoses:

Oncocytomas closely resemble primary renal malignancies on imaging, particularly other oncocytic renal neoplasms such as chromophobe renal cell carcinoma and type 2 papillary renal cell carcinoma. They can be difficult to distinguish even with active surveillance, as renal oncocytomas have been shown to demonstrate preoperative growth rates similar to renal cell carcinoma [15]. Metastasis to the kidney is another differential consideration. Less common entities such as renal leiomyoma and metanephric adenoma can usually be differentiated from oncocytoma by T2 hypointensity on MR and heterogeneity and necrosis on CT or MR, respectively.

Chromophobe Renal Cell Carcinoma

Chromophobe renal cell carcinoma (chRCC) is a lowgrade renal malignancy that can exhibit aggressive clinical behavior. It has a more favorable prognosis than clear cell or papillary renal cell carcinoma. It represents 3-10% of all renal cell carcinoma with an equal predilection for men and women [2]. Despite its similarity to oncocytoma on CT, chRCC is less likely to demonstrate a central scar, segmental enhancement inversion, and lesion heterogeneity [6-9].

Papillary Renal Cell Carcinoma

Papillary RCC is the second most common renal cell carcinoma behind clear cell RCC. It accounts for 15% of renal cancers [2]. There are two types of papillary RCC, type 1 and type 2. Histologically, type 2 papillary RCC is classified as an oncocytic renal neoplasm, which can resemble oncocytoma on CT. T2 hypointensity on MRI is a helpful signal characteristic to suggest a diagnosis of papillary RCC [16].

Renal Metastasis

Hematologic metastasis to the kidney may mimic the appearance of primary renal neoplasms, such as oncocytoma.

A history of a separate primary malignancy is a clue in distinguishing these entities. However, biopsy or surgical resection may still be necessary in some cases to help guide management.

Treatment & Prognosis:

Because renal oncocytoma closely mimics renal cell carcinoma on imaging, treatment options mirror those for primary renal malignancy. These include resection via partial or total nephrectomy, percutaneous cryoablation, and active surveillance. A patient's overall health and performance status usually dictates management. Patients with pathologically proven renal oncocytoma have excellent prognosis because this benign neoplasm harbors no malignant potential.

TEACHING POINT

While benign renal neoplasms typically do not demonstrate increased FDG uptake on PET/CT imaging, oncocytomas can demonstrate hypermetabolism. Although extremely uncommon, oncocytoma is a differential diagnosis for an incidentally detected hypermetabolic renal mass.

REFERENCES

- 1. Makis W, Ciarallo A, Novales-Diaz JA, Lisbona R. Incidental bilateral renal oncocytoma in a patient with metastatic carcinoma of unknown primary: a pitfall of 18F-FDG PET/CT. Nucl Med Mol Imaging. 2011 Jul;45:308-35. PMID 24900022.
- 2. Kryvenko ON, Jorda M, Argani P, Epstein JI. Diagnostic approach to eosinophilic renal neoplasms. Arch Pathol Lab Med. 2014 Nov;138(11):1531-41. PMID 25357116.
- 3. Akbulut S, Ayhan S, Cakabay B, Arsenal S. Giant Renal Oncocytoma: a Case Report and Review of the Literature. Journal of Medical Case Reports. PMID 20205900.
- 4. Ishigami K, Jones AR, Dahmoush L, Leite LV, Pakalniskis MG, Barloon TJ. Imaging spectrum of renal oncocytomas: a pictorial review with pathologic correlation. Insights Imaging. 2015;6:53-64. PMID 25504153.
- 5. Bird VG, Kanagarajah P, Morillo G, et al. Differentiation of oncocytoma and renal cell carcinoma in small renal masses (<4 cm): the role of 4-phase computerized tomography. World J Urol. 2011 Dec;29(6):787-92. PMID 20717829.
- 6. Pano B, Macias N, Salvador R, et al. Usefulness of MDCT to differentiate between renal cell carcinoma and oncocytoma: development of a predictive model. AJR Am J Roentgenol. 2016 Apr;206(4):764-74. PMID 26914689.
- 7. Choi JH, Kim JW, Lee JY, et al. Comparison of computed tomography findings between renal oncocytomas and chromophobe renal cell carcinoma. Korean J Urol. 2015 Oct;56(10):695-702. PMID 26495070.

- 8. Wu J, Zhu Q, Zhu W, Chen W, Wang S. Comparative study of CT appearances in renal oncocytoma and chromophobe renal cell carcinoma. Acta Radiol. 2016 Apr;57(4):500-6. PMID 25972369.
- 9. Dhyani M, Grajo JR, Rodriguez D, et al. Aorta-Lesion-Attenuation-Difference (ALAD) on contrast-enhanced CT: a potential imaging biomarker for differentiating malignant from benign oncocytic neoplasms. Abdom Radiol (NY). 2017 Feb 14 [epub ahead of print]. PMID 28197683.
- 10. Choudhary S, Rajesh A, Mayer NJ, Mulcahy KA, Haroon A. Renal oncocytoma: CT features cannot reliably distinguish oncocytoma from other renal neoplasms. Clin Radiol 2009 May;64(5):517-22
- 11. Namura K, Minamimoto R, Yao M, et al. Impact of maximum standardized uptake value (SUVmax) evaluated by 18-Fluoro-2-deoxy-D-glucose positron emission tomography/computed tomography (18F-FDG-PET/CT) on survival for patients with advanced renal cell carcinoma: a preliminary report. BMC Cancer 2010; 10:667–673. PMID 211291184.
- 12. Blake MA, McKernan M, Setty B, Fischman AJ, Mueller PR. Renal oncocytoma displaying intense activity on 18F-FDG PET. AJR Am J Roentgenol. 2006 Jan;186:269–271. PMID 16357422.
- 13. Zukotynski K, Lewis A, O'Regan K, Jacene H, Krajewski K, Israel D. PET/CT and renal pathology: A blind spot for radiologists? Part I, primary pathology. AJR Am J Roentgenol. 2012 Aug;199:W163-W167. PMID 22826417.
- 14. Conner JR, Hirsch MS, Jo VY. HNF1 β and S100A1 are useful biomarkers for distinguishing renal oncocytoma and chromophobe renal cell carcinoma in FNA and core needle biopsies. Cancer Cytopathol. 2015 May;123(5):298-305. PMID 25739652.
- 15. Kurup AN, Thompson RH, Leibovich BC, et al. Renal oncocytoma growth rates before intervention. BJU Int 2012 Nov;110(10):1444-8. PMID 2250366.
- 16. Oliva MR, Glickman JN, Zou KH, et al. Renal cell carcinoma: t1 and t2 signal intensity characteristics of papillary and clear cell types correlated with pathology. AJR Am J Roentgenol 2009 Jun;192(6): 1524-30. PMID 19457814.
- 17. Liu S, Lee S, Rashid P, et al. Active surveillance is suitable for intermediate term follow-up of renal oncocytoma diagnosed by percutaneous core biopsy. BJU Int. 2016 Oct;118 Suppl 3:30-34. PMID 27457972.
- 18. Kochhar R, Brown RK, Wong CO, Dunnick NR, Frey KA, Manoharan P. Pictorial Essay: Role of FDG PET/CT in imaging of renal lesions. J Med Imaging Radiat Oncol. 2010 Aug;54(4):347-57. PMID 20718915.

www.RadiologyCases.com

Journal of Radiology Case Reports

FIGURES

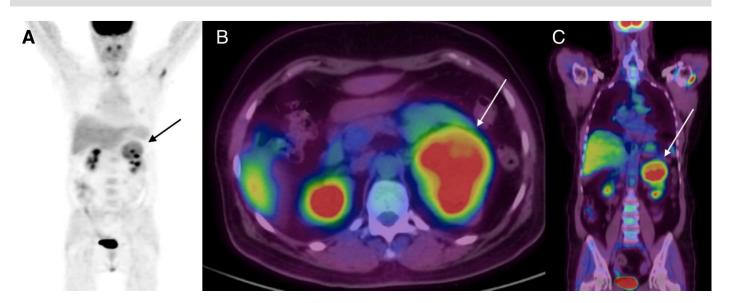

Figure 1: 65 year-old female with a left-sided renal oncocytoma. Coronal maximum intensity projection images from a PET exam utilizing 13 mCi F18-FDG after 12 hours of fasting with images obtained 90 minutes after injection (A) demonstrate a well-circumscribed mass in the upper pole of the left kidney with increased FDG uptake (arrow). The 7 cm tumor extends from the superior left kidney with mass effect on surrounding structures. Fused axial (B) and coronal (C) PET/CT images (unenhanced with 5 mm thick slices) demonstrate increased FDG uptake in the mass with an SUV Max of 4.4 (arrows). There are no local or distant hypermetabolic metastatic lesions.

Journal of Radiology Case Reports

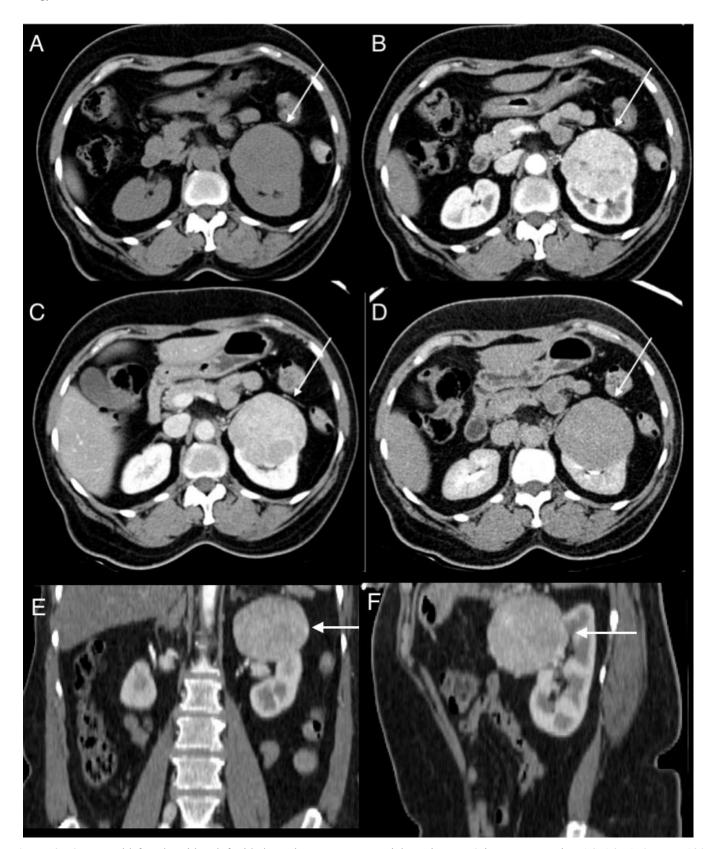

Figure 2: 65 year-old female with a left-sided renal oncocytoma. Axial CT images (Siemens Sensation 16, 165-170 mAs, 120 kVp, 5 mm slice thickness) in the non-contrast (A), arterial (B), venous (C), and 7 minute delayed (D) phases before and after 100 mL Omnipaque 350 intravenous contrast demonstrate a well-circumscribed exophytic 7.0 x 6.5 x 6.7 cm mass emanating from the anterior superior pole of the left kidney with heterogeneous arterial enhancement and progressive washout on later phases (arrows). There is mild displacement of adjacent structures but no direct invasion into nearby organs. Coronal (E) and sagittal (F) reformatted images in the arterial phase showing the exophytic left renal mass (arrows) with a clear fat plane between the left adrenal gland and bowel.

Genitourinary

Radiology:

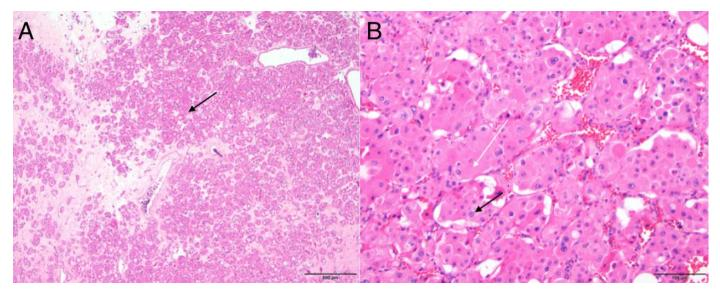

Figure 3: 65 year-old female with a left-sided renal oncocytoma. Hematoxylin and eosin stain. A. Tumor demonstrating nests and occasional tubules (arrow) embedded in a hypocellular hyalinized stroma (40x magnification). B. Nested architecture of cells with abundant eosinophilic granular cytoplasm (white arrow) and prominent central nucleoli (black arrow) (200x magnification).

		www.l
		www.RadiologyCases.com
Etiology	Renal oncocytomas arise from epithelial cells [2]	
Incidence	Oncocytomas represent approximately 5% of all solid renal tumors [1]	
Gender Ratio	There is a 2-3:1 male-to-female ratio [2]	
Age Predilection	Oncocytomas usually present between 50-60 years of age [2]	
Risk Factors	There are no known risk factors, however, co-existing renal cell carcinoma may occur	
Treatment	Oncocytomas are typically surgically resected as these are difficult to distinguish from renal cell carcinoma preoperatively. However, patients with biopsy proven oncocytoma can be conservatively managed through active surveillance [17].	
Prognosis	The prognosis is excellent as oncocytomas are benign neoplasms with no metastatic potential	
Findings on Imaging	on Imaging CT and MRI typically show an avidly enhancing renal mass and may show central scar. In rare instances, oncocytoma can be hypermetabolic on PET imaging.	

Table 1: Summary table of Renal Oncocytoma.

Genitourinary

Radiology:

Smith et al.

Differential Diagnosis	CT Findings	MRI Findings	PET Findings
Renal Oncocytoma	Homogenous or heterogeneous attenuation with avid early enhancement Central stellar non-enhancing scar	 T1: hypointense compared to renal cortex T2: hyperintense compared to renal cortex, may demonstrate hypointense central stellate scar 	May have uptake of FDG [18]
Renal Cell Carcinoma	Variable enhancement during corticomedullary and nephrographic phases +/- necrosis +/- Extension into venous circulation	 T1: heterogeneous due to necrosis, hemorrhage and solid components T2: hyperintense (clear cell), hypointense (papillary) [16] 	May be PET-positive [18]
Renal Leiomyoma	 Well-circumscribed margins Capsular/subcapsular or peripelvic origin Minimal parenchymal distortion No extra-renal invasion 	 T1: heterogeneous with internal areas of hypointensity T2: uniform hypointense signal Avid homogenous contrast enhancement. 	No significant FDG avidity
Metanephric Adenoma	 Hyperattenuating mass Heterogeneous, hypovascular with foci of hemorrhage and necrosis Calcification 	T1: hypointense signalT2: slightly hyperintense	PET not applied
Renal Metastasis	 Solid organ metastases Hematogenous spread Small, multicentric and bilateral 	 T2: hyperintense +/- multifocal Hematogenous spread 	• Intense FDG uptake from common sources of renal metastasis (lymphoma, lung cancer, non-mucinous colon cancer) [18]

Table 2: Differential diagnosis table for Renal Oncocytoma.

ABBREVIATIONS

CT - computed tomography F18-FDG - fluorodeoxyglucose MRI - magnetic resonance imaging PET - positron emission tomography

KEYWORDS

Oncocytoma; PET/CT; Renal cell carcinoma; FDG-avid; Renal mass

Online access

This publication is online available at: www.radiologycases.com/index.php/radiologycases/article/view/3117

Peer discussion

Discuss this manuscript in our protected discussion forum at: www.radiolopolis.com/forums/JRCR

Interactivity

This publication is available as an interactive article with scroll, window/level, magnify and more features.

Available online at www.RadiologyCases.com

Published by EduRad

