Vascular Eagle's Syndrome: Two Cases Illustrating Distinct Mechanisms of Cerebral Ischemia

Abdulrahman Aldakkan^{1,2}, Marshall Dunn³, Nebras M Warsi^{1*}, Alireza Mansouri¹, Thomas R Marotta⁵

1. Division of Neurosurgery, Department of Surgery, University of Toronto, Toronto, Ontario, Canada

2. Division of Neurosurgery, Department of Surgery, College of Medicine, King Saud University, Riyadh, Saudi Arabia

3. Department of Radiology, Dalhousie University, Halifax, Nova Scotia, Canada

4. Department of Diagnostic & Therapeutic Neuroradiology, St. Michael's Hospital, Toronto, Ontario, Canada

* Correspondence: Nebras Warsi, Division of Neurosurgery, University of Toronto, 399 Bathurst Street, WW 4-427, Toronto, ON, M5T 2S8, Canada

(🔀 nebras.warsi@mail.mcgill.ca)

Radiology Case. 2017 Aug; 11(8):1-7 :: DOI: 10.3941/jrcr.v11i8.3040

ABSTRACT

We report two cases of Vascular Eagle's Syndrome, which demonstrate two distinct mechanisms of cerebral ischemia. In the first case, hemodynamic transient cerebral ischemia arose as a direct result of compression of the internal carotid artery (ICA). In the second, embolic large left middle cerebral artery (MCA) infarction as a result of a thrombus from a pseudoaneurysmal dilatation of the left ICA.

CASE REPORT

CASE REPORT

Case 1:

A 69-year-old male presented with a history of intermittent left arm weakness and numbness upon turning his head to the right. This was not always reproducible on examination and he was otherwise neurologically intact. His past clinical history was significant for a right carotid endarterectomy 14 months prior to his presentation, hypertension, hyperlipidemia, and a 20 pack-year smoking history. CT arteriogram (CTA) demonstrated expected post-surgical changes at the endarterectomy site and an elongated styloid process that crossed the internal carotid medial to the angle of the mandible and extended to the hyoid bone (Figure 1). Moreover, the anterior and right posterior communicating arteries were absent and this was best demonstrated on the three 3-dimensional (3D) CTA (Figure 2).

Catheter angiography demonstrated no significant ICA narrowing with the head in neutral position (Figure 3A). When the head was turned to the right, catheter angiography showed

significant right ICA stenosis where the ossified stylohyoid crossed the ICA (Figure 3B). The patient experienced presyncopal episode and left arm weakness in that position during the angiography.

<u>Case 2:</u>

An 85-year-old male presented to a community hospital with receptive and expressive aphasia, right facial droop, right hemiparesis and right-side gaze preference. His motor symptoms resolved over a number of days but his aphasia persisted so he was referred to a tertiary care centre for assessment. His past medical history was significant for a left lobar hemorrhage 5 years ago, chronic renal disease and dyslipidemia. He was a non-smoker. EKG and Echocardiography demonstrated neither atrial fibrillation nor cardiac thrombus. CTA demonstrated an 8 mm pseudoaneurysm of the left ICA at the level of the second cervical vertebra containing a thrombus along with an ossified stylohyoid ligament adjacent to the pseudoaneurysm (Figures 4 and 5A). Diffusion weighted imaging (DWI) and apparent diffusion coefficient (ADC) on a three-tesla magnetic

resonance imaging (3-T MRI) showed a left middle cerebral artery territory infarction (Figure 6). Follow-up imaging with CT arteriogram one year later demonstrated resolution of the pseudoaneurysmal thrombus, which had likely embolized to cause the infarction (Figure 5B).

DISCUSSION

Etiology & Demographics:

Watt Eagle, an American Otolaryngologist, first described Eagle's Syndrome in the late 1930s [1-4]. Eagle's Syndrome is the combination of either an elongated styloid process or calcified stylohyoid ligament with one of two symptom complexes [1-4]. It can be subdivided into the classical and carotid types. Approximately 4% of the population incidentally have a lengthened styloid process but are said to have Eagle's Syndrome only if it causes classical or carotid type symptoms [5]. A normal styloid process is no longer than 3 cm. [5].

Clinical & Imaging Findings:

Journal of Radiology Case Reports

In the classical subtype the extended styloid process compresses adjacent cranial nerves (namely CN V3, VII, IX, X, XII) causing dysphagia, odynophagia, glossopharyngeal neuralgia, dysphonia, ipsilateral anterior neck pain radiating to the face, or globus sensation [1,6,7]. In the carotid subtype the extended styloid compresses the internal or common carotid artery resulting in cerebral ischemic symptoms such as weakness, numbness, aphasia or visual changes [1,6,8]. While Carotid Eagle's Syndrome is an uncommon cause of ischemic stroke it should be considered if ischemic symptoms vary with head position, if the styloid process is palpable in the tonsillar fossa or if palpation over the styloid process causes ischemic symptoms [6]. The elongated styloid process is visible on plain films but CT angiography is the gold standard for diagnosis as it allows for assessment of carotid artery and cranial nerve compression [9]. Conventional angiography can be used in cases where ischemic symptoms are positional or if the CT angiography is equivocal but Carotid Eagle's syndrome is strongly suspected.

Treatment & Prognosis:

In the classical subtype patients can be reassured that the syndrome is benign and pain can be managed with over-thecounter analgesics [10 - 12]. In the carotid subtype or in classical subtype with refractory symptoms, the elongated styloid process can be resected via either an intraoral or pharyngeal approach [10 - 12]. The intraoral approach requires ipsilateral tonsillectomy and carries the risk of retropharyngeal infection, airway edema and tenuous vascular control [10 - 12]. The pharyngeal approach carries the risk of injury to the marginal mandibular branch of the facial nerve [10 - 12]. As such most surgeons prefer a pharyngeal approach via an anterior sternocleidomastoid incision [5, 12].

Differential Diagnoses:

The differential diagnosis of Eagle's syndrome is broad and largely based on pathologies that can mimic its symptomatology. Pain located predominantly in the face and anterior neck may be secondary to third-molar impaction, spine, arthritic degeneration of the cervical or temporomandibular joint dysfunction; however, these conditions are unlikely to produce the other associated cranial nerve deficits that may be associated with classical Eagle's syndrome [13]. Glossopharyngeal and trigeminal neuralgia may also present predominantly with odynophagia and facial pain, respectively [13]. In these cases, the pain tends to be sharp and stabbing in quality, rather than the dull, constant, pain reported by patients with classical Eagle's syndrome [10 -12]. Finally, tumors of the head and neck may produce a constellation of neck pain and lower cranial nerve dysfunction and should be considered in the differential for Eagle's syndrome [13]. Positional cerebral ischemia, as seen in the first case, is virtually pathognomic for carotid Eagle syndrome [6].

Case Discussion:

In both patients, the elongated styloid process came into contact with the internal carotid artery leading to symptomatic cerebral ischemia. In the first patient, the likely cause of ischemic symptoms was direct compression of the carotid artery by the elongated styloid process. The patient's rightsided cerebral perfusion was entirely dependent on the right internal carotid artery because of the absent anterior and right posterior communicating arteries. As such, when the right internal carotid was compressed by the elongated styloid, hemodynamic right cerebral ischemia occurred resulting in left-sided symptoms (Figure 3). The patient declined surgical treatment, therefore, he was counselled regarding neck positioning and was followed-up with conservative treatment. In the second patient, the likely cause of ischemic stroke was embolization from pseudoaneurysmal thrombus as he had no evidence of cardiac disease and had very limited carotid atherosclerotic disease. The pulsations of the ICA along with the close relationship to the elongated styloid process probably led to repetitive micro-trauma to the ICA leading to the pseudoaneurysm formation with internal thrombus. The patient was managed medically with daily low dose Aspirin to prevent further ischemic events.

This patient had no new events while on Aspirin and one year imaging follow up showed resolution of the thrombus (Figure 5B).

TEACHING POINT

In an ischemic stroke or transient ischemic attack without apparent cause, radiologists should make sure to look specifically at the styloid process on a CT head. In cases with an elongated styloid process or ossified stylohyoid ligament, Eagle's Syndrome might be the cause of the stroke.

REFERENCES

1. Eagle W. Symptomatic elongated styloid process; report of two cases of styloid process carotid artery syndrome with operation. Archives of otolaryngology. 1949; 49: 490-503. Pubmed 18131173.

2. Eagle W. Elongated styloid process: report of two cases. Archives of otolaryngology. 1937; 25:584-87. DOI: 10.1001/archotol.1937.00650010656008.

3. Eagle W. Elongated styloid process. Further observation and a new syndrome. Archives of otolaryngology. 1948; 47: 630-40. Pubmed 18894764.

4. Eagle W. Elongated styloid process; symptoms and treatment. Archives of otolaryngology. 1958; 67: 172-76. DOI: 10.1001/archotol.1958.00730010178007.

5. Piagkou M, Anagnostopoulou S, Kouladouros K, Piagkos G. Eagle's syndrome: a review of the literature. Clinical anatomy. 2009; 22: 545 – 558. Pubmed: 19418452.

6. Constantinides F, Vidoni G, Bodin C, Di Lenarda R. Eagle's syndrome: signs and symptoms. Journal of craniomandibular and sleep practice. 2013; 1: 56-60. Pubmed: 23461263.

7. Aral IL KI, Gungor N. Eagle's syndrome masquerading as pain of dental origin. Case report. Australian dental journal 1997; 42: 18-19. Pubmed: 9078641.

8. Farhat HI, Elhammady MS, Ziayee H, Aziz-Sultan MA, Heros RC. Eagle syndrome as a cause of transient ischemic attacks. Journal of neurosurgery. 2009; 110: 90-3. Pubmed: 18821836.

9. Beder E OO, Karatayli OS, Anadolu Y. Three-dimensional computed tomography and surgical treatment for Eagle's syndrome. Ear nose & throat journal. 2006; 85: 443-45. Pubmed: 16909816.

10. Chrcanovic BR, Custodio AL, de Oliveira DR. An intraoral surgical approach to the styloid process in eagle's syndrome. Oral and maxiollofacial surgery. 2009; 13: 145-51. Pubmed: 19621249.

11. Martin TJ, Friedland DR, Merati AL. Transcervical resection of the styloid process in eagle syndrome. Ear nose & throat journal 2008; 87: 399-401. Pubmed: 18633935.

12. Muderris T, Bercin S, Sevil E, Beton S, Kiris M. Surgical Management of elongated styloid process: intraoral versus transcervical. European archives of otolaryngology. 2014; 271: 1709-1713. Pubmed: 23982667.

13. Pinheiro TG, Soares VY, Ferreira DB, Raymundo IT, Nascimento LA, Oliveira CA. Eagle's Syndrome. International Archives of Otorhinolaryngology. 2013; 17(3): 347-350. Pubmed: 25992033.

FIGURES

Figure 1: 69-year-old male with compression of the right ICA secondary to Eagle's syndrome. FINDINGS: Coronal (Fig. 1A) and Sagittal (Fig. 1B) contrast enhanced CT of the head and neck demonstrate postendarterectomy appearance of the right ICA with an ipsilateral significantly elongated styloid process (arrows). TECHNIQUE: Coronal (Fig. 1A) and Sagittal (Fig 1B) CTA, 3 mm slice thickness using Visipaque (320 mgl/ml) injected at a rate of 5 ml/sec for a total volume of 65 ml.

www.RadiologyCases.com

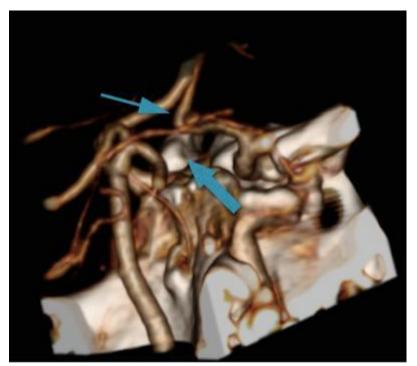

Figure 2: 69-year-old male with compression of the right ICA secondary to Eagle's Syndrome. FINDINGS: 3D CTA of the Circle of Willis demonstrates absent AComm (thin arrow) and absent PComm arteries (thick arrow). The arrows are pointing to the usual anatomical locations of both vessels.

TECHNIQUE: 3D reconstruction from a 3 mm slice thickness CTA using Visipaque (320 mgl/ml) injected at a rate of 5 ml/sec for a total volume of 65 ml

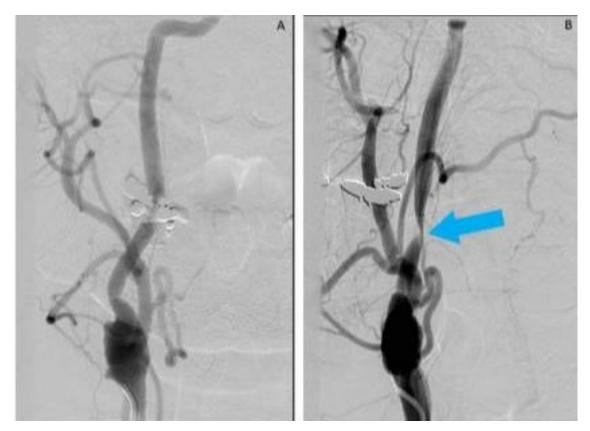

Figure 3: 69-year-old male with compression of the right ICA secondary to Eagle's syndrome. FINDINGS: Catheter angiogram in the arterial phase demonstrates normal filling in the post-endarectomy right ICA (Fig. 3A). When the patient turns his head to the right (Fig. 3B), severe right ICA stenosis is noted (arrow). TECHNIQUE: Catheter angiogram of right common carotid artery using Omnipaque 300 (300mgl/ml) with the injection rate of 5 ml/sec for total volume of 12 ml.

www.RadiologyCases.com

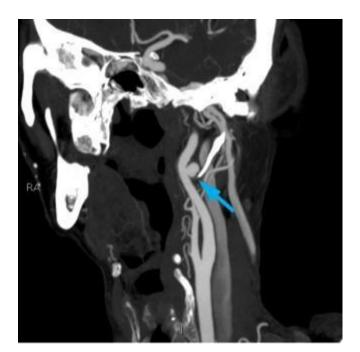

Figure 4: 85-year-old male with compression and a pseudoaneurysmal dilatation of the left ICA secondary to Eagle's syndrome. FINDINGS: Sagittal CTA of the neck demonstrates an 8 mm left ICA pseudoaneurysm with a thrombus. The tip of the elongated styloid process abutting the posterior aspect of the ICA (arrow) is also noted.

TECHNIQUE: Sagital CTA, 3 mm slice thickness using Visipaque (320 mgl/ml) injected at a rate of 5 ml/sec for a total volume of 65 ml

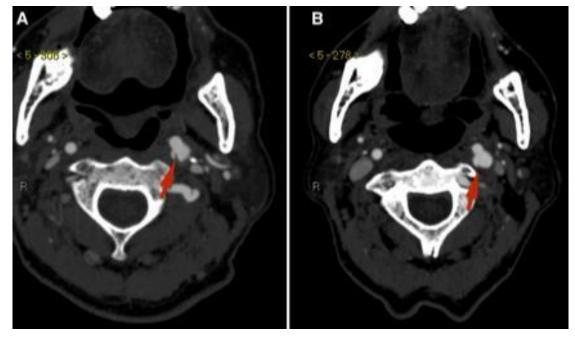

Figure 5: 85-year-old male with compression and a pseudoaneurysmal dilatation of the left ICA secondary to Eagle's syndrome. FINDINGS: Axial CTA of the neck demonstrates an 8 mm left ICA pseudoaneurysm with a thrombus (figure 5A) and the resolution of the thrombus one year later (figure 5B) pointed by the red arrows. TECHNIQUE: Axial CTA 3 mm slice thickness using Visipague (320 mg/ml) injected at a rate of 5 ml/sec for a total volume of

TECHNIQUE: Axial CTA, 3 mm slice thickness using Visipaque (320 mgl/ml) injected at a rate of 5 ml/sec for a total volume of 65 ml

www.RadiologyCases.com

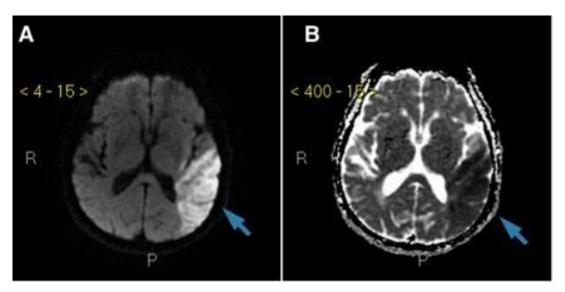

Figure 6: 85-year-old male with thromboembolic infarction in the territory of the left MCA caused by a left ICA thromboembolism secondary to Eagle's syndrome.

FINDINGS: Axial diffusion-weighted image (figure 6A) and axial apparent diffusion coefficient (figure 6B) 3T-MRI scan of the head demonstrating diffusion restriction suggesting infarction in the territory of the left MCA (arrows). TECHNIQUE: Axial diffusion-weighted and apparent diffusion coefficient 3T-MRI of the head.

Etiology	Unknown		
Incidence	4% of general population have elongated styloid process, 4% of those with elongated styloid process are		
	symptomatic (classical or carotid type)		
Gender ratio	1:1		
Age predilection	Occurs most frequently in patients older than 40		
Risk factors	Prior Tonsillectomy, calcium metabolism disorders (ex. Chronic kidney disease), Trauma (8)		
Treatment	Resection of elongated styloid process		
Prognosis	Resection is curative		
Imaging Findings	Plain Film – Elongated styloid process		
	CT – Elongated styloid process +/- signs of vascular compression, pseudoaneurysm or nerve compression		
	Conventional Angiography - +/- compression of carotid artery with head turning or pseudoaneurysm		

 Table 1: Summary table of Vascular Eagle's Syndrome.

Journal of Radiology Case Reports

Journal of Radiology Case Reports

Differential Diameria	Dadiagraphy	СТ	MRI
Differential Diagnosis Eagle's Syndrome	 Radiography Elongated styloid process Conventional Angiography +/- compression of carotid artery with head turning or pseudoaneurysm 	Elongated styloid process +/- signs of vascular compression, pseudoaneurysm or nerve compression	
Temporomandibular Joint Dysfunction	 May demonstrate bony erosion of the temporomandibular joint Ultrasound – joint effusion as well as cartilaginous erosion 	• Degenerative changes of the joint +/- fractures	• Joint effusion, retrodiscal layer rupture, disk injury or displacement at the mandibular condyle
Third-molar impaction	• Vertical relationship of third molar to the second molar		
Cervical spondylosis	• Degenerative changes to the cervical spine	• Degenerative changes +/- narrowing of neural foramen or central canal	• Degenerative changes +/- disc pathology +/- narrowing of central canal or spinal cord compression
Glossopharyngeal & Trigeminal neuralgias			MRI and MRA are used to assess the nerve, particularly the T2 FIESTA sequence. Contrast is also necessary to look for abnormal enhancement. Finally, MRA may demonstrate an abnormal vascular loop at the root entry zone of the nerve
Head & Neck neoplasm		• May demonstrate asymmetry in the neck with well or ill- defined mass +- compression of surrounding structures including trachea and esophagus	• Should demonstrate well or ill- defined lesion within neck that may enhance on Gadolinium sequences. May also demonstrate invasion or compression of adjacent cranial nerves, muscles, trachea, esophagus, and other structures

Table 2: Differential diagnosis table for Vascular Eagle's Syndrome.

ABBREVIATIONS

AComm Anterior Communicating Artery CTA CT Angiography ICA Internal Carotid Artery MCA Middle Cerebral Artery MRI Magnetic Resonance Imaging PComm Posterior Communicating Artery

KEYWORDS

Eagle Syndrome; Carotid Thromboembolism; Carotid Pseudoaneurysm; Positional Cerebral Ischemia; Thromboembolic Stroke; Brain; Carotid Artery; MRI; CT; CT Angiography

Online access

This publication is online available at: www.radiologycases.com/index.php/radiologycases/article/view/3040

Peer discussion

Discuss this manuscript in our protected discussion forum at: www.radiolopolis.com/forums/JRCR

Interactivity

This publication is available as an interactive article with scroll, window/level, magnify and more features. Available online at www.RadiologyCases.com

Published by EduRad

www.EduRad.org