# Lipofibromatous Hamartoma of the Median Nerve: A Case Report

Haris N. Shekhani<sup>1\*</sup>, Tarek Hanna<sup>1</sup>, Jamlik-Omari Johnson<sup>1</sup>

1. Division of Emergency Radiology, Emory University, Atlanta, GA, USA

\* Correspondence: Haris Naseem Shekhani, Emory Department of Radiology and Imaging Sciences, Division of Emergency Radiology, Emory University Midtown Hospital, 550 Peachtree St NE, Atlanta, GA 30308, USA
(All haris.shekhani@emory.edu)

Radiology Case. 2016 Nov; 10(11):1-7 :: DOI: 10.3941/jrcr.v10i11.2787

# ABSTRACT

Lipofibromatous hamartoma is a rare and slow growing benign fibro-fatty tumor. It is characterized by the proliferation of mature adipocytes within the epineurium and the perineurium of the peripheral nerves. In the upper extremity, it most commonly affects the median nerve. Median nerve involvement commonly leads to pain, numbness, paresthesia and carpal tunnel syndrome. This article presents a case of lipofibromatous hamartoma in an 8-year-old child followed by a discussion of the epidemiology, diagnosis, imaging details and treatment options for this condition.

# CASE REPORT

#### CASE REPORT

An 8-year-old Caucasian male presented to an outpatient orthopaedics center for a follow up evaluation of a mass-like protuberance in the palmar aspect of his right hand (figure1). According to his parents, the mass was present since infancy and had been increasing in size for two years. Although asymptomatic at the time of presentation, history revealed two instances of numbness and tingling in his right hand over the past two years.

Physical examination revealed a soft, non-mobile mass starting at the patient's distal forearm extending toward the 2nd and 3rd digits and ending distal to patient's thenar crease. The area was non-tender, and sensation to light touch was intact. His median, radial, ulnar, anterior and posterior interosseous nerves were all neurologically intact. He had a normal radial pulse and a brisk capillary refill. There was full range of motion in all fingers, and no neurovascular deficit was noted.

Magnetic resonance imaging (MRI) obtained one year prior to presentation (figure 2) displayed lipofibromatous hamartoma (LFH) of the median nerve. The mass measured 2.0 x 1.0 cm in transverse by anteroposterior dimensions with 12 cm proximal-distal extension. Local mass effect and crowding in the region of the carpal tunnel was noted on imaging.

One month prior to presentation, the patient complained of worsening pain in his right hand once or twice a week in his thumb and thenar eminence. Squeezing or grasping activities like writing and focal compression of the mass aggravated the pain. Rest quickly resolved the discomfort. The patient noted no numbness, tingling or weakness in his right hand. Repeat MRI was obtained (figure 3). In comparison to imaging 11 months prior, the mass had grown to the following parameters: 2.4 cm x 1.2 cm in transverse by anteroposterior dimensions with 12 cm proximal-distal extension.

Surgical intervention was not recommended given the significant morbidity and the patient's minimal symptoms. The patient was encouraged to modify his activities, such as the way he holds a pencil or other objects or to try and alleviate pressure over this area. Otherwise the patient was told to continue observation and return to clinic if any new symptoms should arise. He was scheduled to have a one-year follow-up with a repeat MRI.

#### DISCUSSION

## Etiology and Demographics:

Lipofibromatous hamartoma is a rare and benign fibrofatty tumor that is characterized by the proliferation of mature adipocytes within the epineurium and the perineurium of the peripheral nerves [1-13]. The etiology LFH is unknown, but it likely has a congenital origin with the vast majority of cases occurring in infants and less commonly in children and young adults [3, 13]. As of a 2013 comprehensive literature review by Tahiri et al., there have been 180 known cases of LFH of the median nerve reported; to the authors' knowledge, there have been approximately 10 more cases published since that time [5]. However, the exact worldwide incidence is not well described in the literature. Despite some discrepancy, many authors have found that males are overall slightly more affected than females, while macrodactyly is more predominant in females [2,6]. The first report was published by Mason in 1953 [13, 14]. Many names have been used to describe LFH in the past including fibrolipomatous hamartoma, fibrolipoma, fibrofatty lipofibroma, proliferation, microdystrophia lipomatosa, intraneural lipoma, perineurolipoma, fatty infiltration of the nerve, fatty or fibrous neoplasm of nerve and lipomatosis of nerve [1, 4-6, 10, 15]. In 1969, the term lipofibromatous hamartoma was introduced by Johnson and Bonfiglio and remains the most accurate description of this condition [16].

## Clinical & Imaging Findings:

LFH most commonly affects the median nerve in the upper extremity, accounting for 80% of cases [1, 2, 8, 11, 12]. Ulnar, radial, sciatic, plantar and brachial plexus nerves are other less commonly affected sites of involvement [1, 3, 10]. Involvement of the median nerve typically leads to pain, numbness, paresthesia and carpal tunnel syndrome [1, 8]. Symptoms often arise in the third and fourth decade [1, 8]. The most common characteristic associated with LFH is macrodactyly, which occurs in approximately 30% of cases [1-4, 10].

There have been no clear guidelines established for the diagnosis and treatment of LFH [5]. LFH can be diagnosed by ultrasonography (US), computed tomography (CT) and magnetic resonance imaging (MRI)[5, 8]. US displays an enlarged hypoechoic median nerve containing hypoechoic coaxial cable like bundles encased by an echogenic substratum [1, 3, 4]. MRI is generally the imaging modality of choice to assist with diagnosis and surgical planning [8]. The pathognomonic features seen on MRI are serpiginous hypointense nerve fibers (coaxial cables) interwoven with abundant T1/T2 hyperintense fatty tissue along the median nerve [2, 4, 5, 7]. An MRI alone is adequate to make a diagnosis, thus a biopsy is not necessary [4].

## <u>Treatment & Prognosis:</u>

The treatment modality for LFH ranges from observation in asymptomatic patients to prophylactic carpal tunnel release (CTR), biopsy and total nerve resection in symptomatic patients [4, 5]. CTR has proven helpful for many with carpal tunnel symptoms, leading to a complete resolution of symptoms [4] and is the mainstay for treatment with neuropathy [5]. A biopsy should be performed with CTR to confirm diagnosis. Patients with worsening symptoms may be required to undgergo intraneural dissection, nerve resection with grafting and debulking [4]. The literature shows mixed results of early aggressive resection. Tumors that infiltrate the nerve are difficult to extract and hard to access. For these patients, performing an epineurotomy and intraneural dissection have seen good results [4]. There have been reported cases post CTR of recurrence of the mass and progression of symptoms leading to more aggressive repeat surgery [17]. Complete excision of a LFH of the median nerve can result in tremendous loss of neurological function. Louis et al. reported 2 patients with secondary surgery who eventually lost all median nerve function [4, 17].

Treatment options for macrodactyly include debulking overgrown tissue, digital amputation, wedge osteotomy, middle phalangectomy with arthroplasty, and epiphysiodesis [5]. Aggressive surgery should be only be used if conservative management fails or when the benefits of surgery outweigh the risks.

#### **Differential Diagnoses:**

Differential diagnoses include traumatic neuroma, neurofibroma, neuroma, schwannoma, ganglion cyst, lipoma, hereditary hypertrophic interstitial neuritis and vascular malformation [2, 3, 5,15,18]. On MRI, LFH is unique in comparison to these differential diagnoses due to its serpiginous, hypointense nerve fibers that are interwoven with abundant T1/T2 hyperintense fatty tissue along the median nerve. neurofibromas and schwannomas may exhibit a target sign. Additionally, schwannomas may also display features such as a split fat sign and fascicular sign. A lipoma exhibits T1 and T2 hyperintensity with complete saturation on fatsuppressed sequences. A ganglion cyst exhibits a fluid mass near a joint or tendon, and hereditary hypertrophic interstitial neuritis shows abnormal foci of high T2 signal intensity on MRI.

#### TEACHING POINT

Lipofibromatous hamartoma is a rare and slow growing benign fibro-fatty tumor that most commonly affects the median nerve. The pathognomonic MR appearance is serpiginous hypointense nerve fibers ("coaxial cables") interwoven with abundant T1 and T2 hyperintense fatty tissue.

#### REFERENCES

1. Afshar A, Assadzadeh O, Mohammadi A. Ultrasonographic diagnosis of lipofibromatous hamartoma of the median nerve. Iranian journal of radiology : a quarterly journal published by the Iranian Radiological Society. 2015;12(1):e11270. PMID: 25793084

2. Al-Jabri T, Garg S, Mani GV. Lipofibromatous hamartoma of the median nerve. Journal of orthopaedic surgery and research. 2010;5:71. PMID: 20920178

**Journal of Radiology Case Reports** 

3. Nardella D, Sohawon S, Carlier A. Lipofibromatous hamartoma of the median nerve. Three case reports. Journal of plastic, reconstructive & aesthetic surgery : JPRAS. 2009;62(9):e314-7. PMID: 18485849

4. Agarwal S, Haase SC. Lipofibromatous hamartoma of the median nerve. The Journal of hand surgery. 2013;38(2):392-7; quiz 7. PMID: 23266006

5. Tahiri Y, Xu L, Kanevsky J, Luc M. Lipofibromatous hamartoma of the median nerve: a comprehensive review and systematic approach to evaluation, diagnosis, and treatment. The Journal of hand surgery. 2013;38(10):2055-67. PMID: 23684521

6. Kini JR, Kini H, Rau A, Kamath J, Kini A. Lipofibromatous Hamartoma of the Median Nerve in Association with or without Macrodactyly. Turk patoloji dergisi. 2014. PMID: 25371022

7. Sheela Devi CS, Suchitha S, Sunila R, Manjunath GV. Lipofibromatous hamartoma of median nerve. Indian journal of pathology & microbiology. 2010;53(1):177-8. PMID: 20090264

8. Sirinoglu H, Sonmez A, Sav A, Numanoglu A. Lipofibromatous hamartoma of the median nerve. Annals of plastic surgery. 2010;65(2):174-6. PMID: 20606583

9. Patil VS, Nagle S. Lipofibromatous hamartoma of the median nerve: A case report and review of the literature. Indian journal of plastic surgery : official publication of the Association of Plastic Surgeons of India. 2009;42(1):122-5. PMID: 19881034

10. Ulrich D, Ulrich F, Schroeder M, Pallua N. Lipofibromatous hamartoma of the median nerve in patients with macrodactyly: diagnosis and treatment of a rare disease causing carpal tunnel syndrome. Archives of orthopaedic and trauma surgery. 2009;129(9):1219-24. PMID: 18615252

11. Jung SN, Yim Y, Kwon H. Symmetric lipofibromatous hamartoma affecting digital nerves. Yonsei medical journal. 2005;46(1):169-72. PMID: 15744823

12. Kameh DS, Perez-Berenguer JL, Pearl GS. Lipofibromatous hamartoma and related peripheral nerve lesions. Southern medical journal. 2000;93(8):800-2. PMID: 10963513

13. Warhold LG, Urban MA, Bora FW, Jr., Brooks JSJ, Peters SB. Lipofibromatous hamartomas of the median nerve. Journal of Hand Surgery.18(6):1032-7. PMID: 8294737

14. Mason ML. Presentation of cases. Proceedings of the<br/>American Society of Surgery of the Hand. J Bone Joint Surg<br/>Am. 1953;35(1):273-5. Available at:<br/>http://jbjs.org/content/35/1/257

15. Bisceglia M, Vigilante E, Ben-Dor D. Neural lipofibromatous hamartoma: a report of two cases and review of the literature. Advances in anatomic pathology. 2007;14(1):46-52. PMID: 17198311

16. Johnson RJ, Bonfiglio M. Lipofibromatous hamartoma of the median nerve. The Journal of bone and joint surgery American volume. 1969;51(5):984-90. PMID: 5798113

17. Louis DS, Hankin FM, Greene TL, Dick HM. Lipofibromas of the median nerve: long-term follow-up of four cases. The Journal of hand surgery. 1985;10(3):403-8. PMID: 3998425

18. Maki DD, Yousem DM, Corcoran C, Galetta SL. MR imaging of Dejerine-Sottas disease. American journal of neuroradiology.1999 20 (3):378-380. PMID: 10219400

# FIGURES

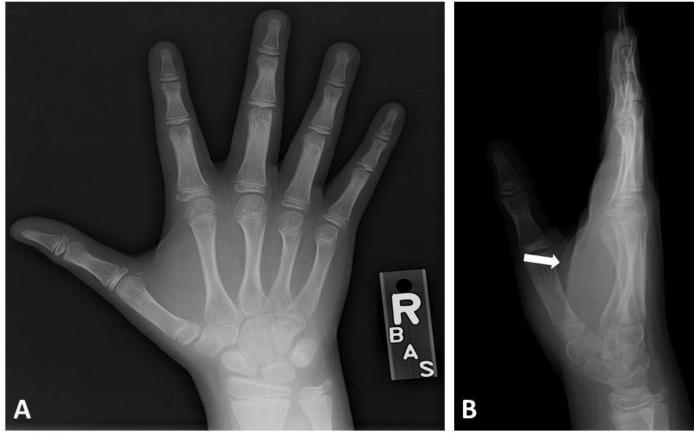

Figure 1: 8-year-old male with LFH of the median nerve.

FINDINGS: Initial frontal (A) and lateral (B) radiographs demonstrate enlargement of thenar eminence of right hand (white arrow). The actual substance of the LFH is not visible by plain radiography. TECHNIQUE: Frontal and lateral radiographs of the right hand.

www.RadiologyCases.com

Journal of Radiology Case Reports

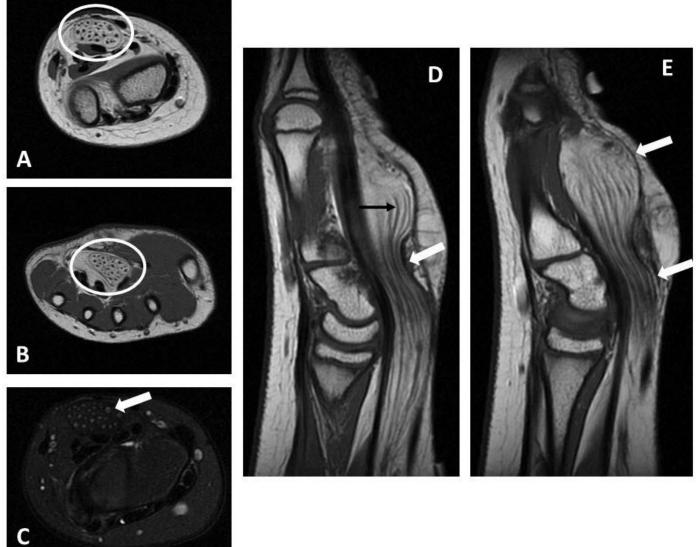

Figure 2: 8-year-old male with LFH of the median nerve.

FINDINGS: (A) and (B) are axial T1-weighted images through the distal forearm and mid-hand respectively. The intrinsically T1hyperintense fat surrounds and separates the T1-hypointense nerve bundles; the LFH mass, which measures 1 x 2 x 12 cm in total, is circled. (C) Proton density fat-suppressed (PDFS) axial image; the fatty substance of the mass here suppresses and the nerve bundles are visible as slightly hyperintense dots (arrow). (D) Sagittal T1-weighted image shows the fatty LFH with cable-like T1hypointense nerve bundles (black arrow). A white arrow depicts the point of compression as the mass passes through the carpal tunnel. (E) Sagittal T1-weighted image with white arrows demarcating the palmar border of the LFH.

TECHNIQUE: 3 Tesla non-contrast MR imaging of the right wrist with a quad knee coil with FOV=17 cm and slice thickness of 2 mm. T1-weighted imaging with TR=783 and TE=9. PDFS imaging with TR=3050 and TE=50.

Journal of Radiology Case Reports

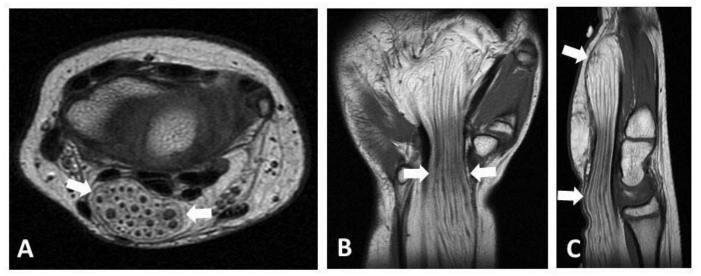

## Figure 3: 8-year-old male with LFH of the median nerve.

FINDINGS: Repeat non-contrast MRI obtained 11 months later in the same patient demonstrating interval growth. (A)-(C) T1weighted axial, coronal, and sagittal images respectively with arrows delineating the borders (white arrows) of the LFH - which is larger in cross-sectional area than on prior examination. The T1-hypointense coaxial-cable-like nerve bundles are contained within the fatty-substance of the LFH.

TECHNIQUE: 3 Tesla non-contrast MR imaging of the right wrist was performed with a quad knee coil with FOV=17 cm and slice thickness of 2 mm. T1-weighted imaging was performed with TR=783 and TE=9.

Etiology	Lipofibromatous hamartoma is a rare and benign fibro-fatty tumor that is characterized by the proliferation of mature adipocytes within the epineurium and the perineurium of the peripheral nerves. The cause LFH is unknown, but it likely has a congenital origin with the vast majority of cases occurring in the pediatric population. In general, males are slightly more affected than females. Macrodactyly predominated in females.				
Incidence	The exact worldwide incidence is not well described in the literature.				
Gender Ratio	Many authors have found that males are overall slightly more affected than females, while macrodactyly is				
	more predominant in females.				
Age predilection	Congenital. Symptoms usually arise in the third or fourth decade.				
<b>Risk factors</b>	Unknown, congenital.				
Treatment	The treatment modality for LFH ranges from observation in asymptomatic patients to prophylactic carpal				
	tunnel release (CTR), biopsy and total nerve resection in symptomatic patients.				
Prognosis	There is an overall good prognosis.				
Findings on	MRI displays serpiginous hypointense nerve fibers (often referred to as coaxial cables) interwoven with				
imaging	abundant T1/T2 hyperintense fatty tissue along the median nerve.				

**Table 1:** Summary table for Lipofibromatous Hamartoma.

Differential	Imaging				
Diagnosis					
LFH	MRI – Serpiginous, hypointense nerve fibers (often referred to as coaxial cables) interwoven		US Enlarged hypoechoic median nerve containing hypoechoic coaxial cable like bundles encased by an		
	with abundant T1/T2 hyperintense fatty tissue along the median nerve		echogenic substratum		
Ganglion cyst	MRI - Unilocular/multilocular oval fluid mass nearby a joint or tendon		US – Anechoic/hypoechoic cysts (which may be clustered/multiple) with well-defined margins with posterior acoustic enhancement		
Schwannoma	MRI - T1: isointense/hypointense. T2: hyperintense. Split fat sign, target sign, and fascicular sign may be present		CT- Intrinsically isodense or hypodense. Enhancement may be homogeneous or heterogeneous enhancement depending on the size of the tumor		
Neurofibroma	MRI – T1 – Hypointense rim, T2- hyperintense rim. Target sign may be present		CT – Hypodense r		
Lipoma	MRI - T1 and T2 hyperintense with complete saturation on fat- suppressed sequences	CT – Hypodense uniform fatty- attenuation mass with approximate density of negative 100 Hounsfield Units and nearly imperceptible capsule		XR – Low density mass effect	
Hereditary Hypertrophic Interstitial Neuritis	MRI – Abnormal foci of high T2 signal intensity				

Table 2: Differential diagnosis for Lipofibromatous Hamartoma.

# ABBREVIATIONS

CTR = carpal tunnel release LFH = lipofibromatous hamartoma MRI = magnetic resonance imaging

Journal of Radiology Case Reports

# **Online** access

This publication is online available at: www.radiologycases.com/index.php/radiologycases/article/view/2787

# Peer discussion

Discuss this manuscript in our protected discussion forum at: www.radiolopolis.com/forums/JRCR

# Interactivity

This publication is available as an interactive article with scroll, window/level, magnify and more features. Available online at www.RadiologyCases.com

## Published by EduRad



# DI

## KEYWORDS

Lipofibromatous hamartoma; Fibrolipoma; Median nerve; Macrodactyly; Hamartoma; Carpal tunnel; Fibrolipomatous hamartoma; Lipofibroma; Magnetic resonance imaging; Microdystrophia lipomatosa; Intraneural lipoma; Perineurolipoma; Case report