# Visceral artery embolization after endoscopic injection of Enteryx for gastroesophageal reflux disease

Naseem Helo<sup>1\*</sup>, Alex Wu<sup>2</sup>, Eunice Moon<sup>2</sup>, Weiping Wang<sup>2</sup>

1. Department of Radiology, Loma Linda University Medical Center, Loma Linda, CA, USA

2. Section of Interventional Radiology, Imaging Institute Cleveland Clinic Foundation, Cleveland, OH, USA

\* Correspondence: Naseem Helo, Department of Radiology, Loma Linda University Medical Center, 11234 Anderson St, Loma Linda, CA 92354, USA

(Mahelo@llu.edu)

Radiology Case. 2014 Sep; 8(9):21-24 :: DOI: 10.3941/jrcr.v8i9.1861

#### **ABSTRACT**

Gastroesophageal reflux disease (GERD) can be difficult to manage medically and may require endoscopic or surgical interventions. The Enteryx procedure was designed to enhance the gastroesophageal barrier function by endoscopic injection of a copolymer into the lower esophageal sphincter. We present a rare case of a patient who was found to have migration of the copolymer into the celiac trunk and bilateral renal arteries during a work-up for persistent intermittent hematuria, which began shortly after Enteryx therapy for GERD.

# CASE REPORT

# CASE REPORT

A 22-year-old man presented with lower back pain and intermittent painless hematuria. He denied fever, chills, urinary frequency, or other constitutional symptoms. Past medical history was significant for severe gastroesophageal reflux disease (GERD) since age 15, for which he received Enteryx therapy at an outside hospital 6 months before presenting at our hospital. His vital signs and blood tests were within normal limits, and results from a cystoscopy were also normal. A plain radiograph of the abdomen obtained as part of the intravenous pyelogram revealed a curvilinear high-density material at the expected location of the gastroesophageal junction (GEJ), the site of the Enteryx injection. There were additional irregular linear radiopaque densities lateral to L1 to the right and left of the spine, at the region of the renal arteries (Figure 1). In addition, a small filling defect was seen within the upper pole calyx of the right renal collecting system after IV contrast injection, which the interpreting uroradiologist suggested was focal extrinsic compression (Figure 2). Magnetic resonance angiogram of the kidneys did not demonstrate any abnormalities in the renal arteries, and subsequently, renal

arteriography was performed for further evaluation. The flush aortogram demonstrated linear filling defects along the main celiac trunk and both renal arteries (Figure 3A). Right renal arteriogram demonstrated a tubular filling defect at the superior aspect of the main right renal artery (1 cm from the origin) extending into the bifurcations and causing partial occlusion of two segmental arteries (Figure 3B). Similarly, left renal arteriogram demonstrated a linear filling defect along the superior aspect of the proximal vessel (Figure 3C). There were no perfusion defects, arteriovenous malformations, or venous anomalies in either kidney. These findings were most consistent with embolization of Enteryx copolymer into the celiac trunk and renal arteries.

Since the initial presentation, the patient has been followed for 7 years. His renal functions and blood pressure values have remained within normal range. However, the patient continues to suffer from intermittent hematuria.

www.RadiologyCases.com

Journal of Radiology Case Reports

#### DISCUSSION

Treatment strategies for GERD include lifestyle modifications, medical therapy, surgical procedures, and minimally invasive endoscopic therapies that boost the function of the esophageal sphincter. Surgical treatment for GERD is considered in patients with Barrett's esophagus or high volume reflux, those for whom medical management has failed, and patients who are noncompliant with medical therapy. Minimally invasive procedures include thermal ablation, endoscopic suturing, and implantable or injectable agents [1]. Injection of Enteryx (Boston Scientific, Natick, MA, USA) into the lower esophageal sphincter (LES) at the GEJ was one such technique. Early randomized, placebocontrolled studies showed that Enteryx treatment was effective in providing symptomatic relief from GERD [2,3]. However, after reports of multiple serious complications, including death and unintended injection into pleura, mediastinum, and aorta, Boston Scientific Corporation issued a recall of Enteryx on September 23, 2005 [4]. The U.S. Food and Drug Administration (FDA) issued a preliminary public health notification on October 14, 2005, and Enteryx was permanently removed from the market [4]. Although Enteryx was withdrawn from the market, the FDA continues to update information regarding complications associated with Enteryx injections.

Enteryx is a biocompatible polymer (8% weight/volume [W/V] ethylene-vinyl alcohol copolymer) mixed with a radiopaque contrast agent (30% [W/V] tantalum powder) and dissolved in an organic liquid carrier (dimethyl sulfoxide [DMSO]) [3]. Upon injection, DMSO rapidly diffuses into the tissue and precipitates into a spongy polymer. Enteryx injection was performed under both endoscopic and fluoroscopic guidance to ensure intramuscular injection [3]. However, accidental injections into the mediastinum, pleural space, and aorta have occurred. Migration of Enteryx into the celiac artery and bilateral renal arteries associated with persistent hematuria has never been reported in the literature. Because Enteryx is unlikely to be absorbed intravascularly once the material polymerizes in the soft tissue of the LES, we believe that direct injection into the aorta is likely the underlying cause of visceral arterial embolizations of Enteryx.

Inadvertent intra-aortic injection of Enteryx can occur for several reasons. First, the distal esophagus descends along the right side of the descending aorta in the posterior mediastinum and then runs anteriorly and slightly left to the aorta in close proximity. Therefore, there is a potential risk of direct aortic puncture. Second, because Enteryx is injected with a 1-mL syringe, an inadvertent injection may not be readily apparent under fluoroscopy because of the small volume and the rapid vascular dilution and dissipation of the polymer [2].

While chest pain, cough, shortness of breath, dysphagia, and significant weight loss are known complications of Enteryx treatment, gross painless hematuria has never been reported as the initial presenting symptom in patients who underwent Enteryx therapy [4].

There are many possible causes of hematuria, including interstitial nephritis, papillary hemorrhagic cystitis, urolithiasis, and glomerular or nonglomerular causes. The patient's original hematuria may be incidental. However, Enteryx embolization to the renal arteries cannot be excluded as the cause of the patient's hematuria in light of the close temporal relationship, with the procedure occurring only 6 months before presentation. Potential longterm complications could occur as a result of embolization into the renal arteries, such as hypertension and renal function compromise, although these symptoms were not present in this patient. In addition, other Enteryx-like solutions such as Onyx 18 (EV3 Neurovascular, Irvine, CA, USA) have been successfully used to treat arteriovenous fistulas, showing the possibility of Enteryx as an embolic material [2,5].

#### **TEACHING POINT**

Endoscopic injection of Enteryx into the lower esophageal sphincter carries the risk of inadvertent intravascular injection and migration of the polymer into visceral arteries. Although the product has been withdrawn from the market, similar products may be developed in the future and operators need to be aware of the potential complications of such injection and the risks of intravascular embolization. A test in which contrast is injected before the polymer mixture can help ascertain the location of injection and improve the safety of the procedure.

# REFERENCES

- 1. Chen D, Barber C, McLoughlin P, Thavaneswaran P, Jamieson GG, Maddern GJ. Systematic review of endoscopic treatments for gastro-oesophogral reflux disease. Br J Surg 2009; (96):128-36. PMID: 19160349.
- 2. Deviere J, Pastorelli A, Louis H, et al. Endoscopic implantation of a biopolymer in the lower esophageal sphincter for gastroesophageal reflux: a pilot study. Gastrointest Endosc 2002;55:335-41. PMID: 11868005.
- 3. Cohen LB, Johnson DA, Ganz RA, et al. Enteryx implantation for GERD: expanded multicenter trial results and interim postapproval follow-up to 24 months. Gastrointest Endosc 2005;61:650-8. PMID: 15855967.
- 4. U.S. Food and Drug Administration. FDA Preliminary Public Health Notification: Recall of Boston Scientific ENTERYX Procedure Kits and ENTERYX Injector Single Packs for Treatment of Gastroesophageal Reflux Disease (GERD). March 21, 2013. Available at: http://www.fda.gov/MedicalDevices/Safety/AlertsandNotice s/PublicHealthNotifications/ucm064523.htm. Accessed August 26, 2013.
- Onyx Liquid Embolic System. Irvine, CA: Micro Therapeutics, Inc; 2003. Available at: http://www.ev3.net/neuro/us/liquid-embolics/onyx-liquid-embolic-system.htm. Accessed September 27, 2014.

Journal of Radiology Case Reports

#### **FIGURES**

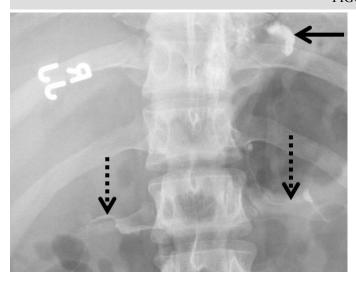

**Figure 1:** A 22-year-old man who presented with intermittent hematuria was found to have visceral artery embolization of injected Enteryx. A plain radiograph of the abdomen showed a cashew nut-shaped radiopaque density at the gastroesophageal junction (solid arrow), suggesting the site of injection of Enteryx. The dotted arrows indicate linear densities in the expected regions of the renal arteries.

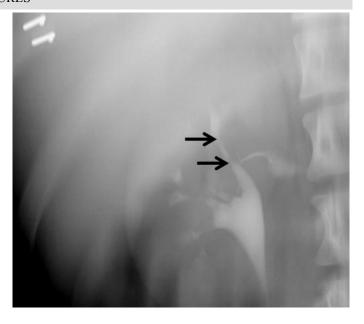

**Figure 2:** A 22-year-old man who presented with intermittent hematuria was found to have visceral artery embolization of injected Enteryx. A plain radiograph of the abdomen taken 11 minutes after intravenous injection of contrast showed a small filling defect within the upper pole calyx of the right renal collecting system (arrows).

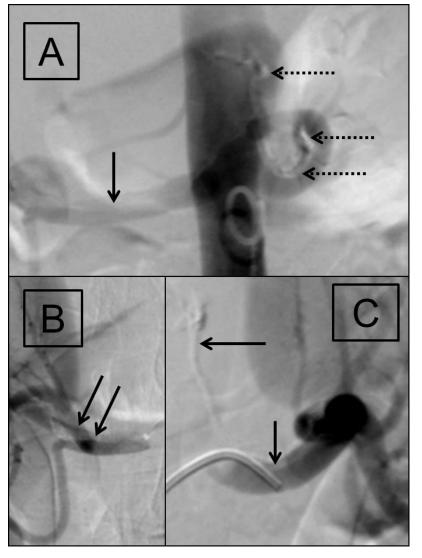

Figure 3 (left): A 22-year-old man who presented with intermittent hematuria was found to have visceral artery embolization of injected Enteryx. (A) Abdominal aorta-renal arteriography demonstrated filling defects at the celiac trunk (long dashed arrow), left (solid arrow) and right (short dashed arrows) renal arteries, indicating migration of Enteryx to those areas. (B) Selective right renal arteriography confirmed the presence of filling defects at the superior aspect of the right renal extending main artery into bifurcation(solid arrows) (C) Selective left renal arteriography also showed filling defects at the superior aspect of the left proximal main renal artery (arrows), suggestive of Enteryx migration.

Etiology	Likely transmural injection of Enteryx through the esophagus into the aorta		
Incidence	Unknown; this is the first case report		
Sex ratio	No specific sex predilection		
Age predilection	No specific age predilection		
Risk factors	Esophagus abutting the aorta		
Treatment	None		
Prognosis	Unknown		
Imaging findings	Filling defects of the visceral arteries on angiogram.		

**Table 1:** Characteristics of visceral artery embolization after Enteryx injection

Differential diagnosis	Intravenous pyelogram	MRI	Angiogram
Medication-induced	No specific findings	No specific findings	No specific findings
hematuria			
Interstitial nephritis-	Persistent patchy nephrogram	No specific findings	Persistent patchy
induced hematuria			nephrogram
Papillary necrosis-	Subtle streak of contrast	Triangular or bulbous cavitation	Excretory phase: subtle
induced hematuria	extending from fornix parallel to	of papilla	streak of contrast extending
	long axis of papilla; triangular or		from fornix parallel to long
	bulbous cavitation of papilla		axis of papilla; triangular or
			bulbous cavitation of papilla
Hemorrhagic cystitis-	Thickened, coarse mucosal folds	Thick-walled bladder, pericystic	No specific findings
induced hematuria	with cobblestone appearance	inflammatory changes	
Urolithiasis-induced	Ureteral calculi; enlarged kidney	No signal; large, detectible	Ureteral calculi; excretory
hematuria	on obstructed side;	signal voids	phase: enlarged kidney on
	hydronephrosis		obstructed side;
			hydronephrosis

Table 2: Differential diagnosis table for hematuria after Enteryx injection

# **ABBREVIATIONS**

GEJ: gastroesophageal junction

GERD: gastroesophageal reflux disease FDA: Food and Drug Administration LES: lower esophageal sphincter

#### **KEYWORDS**

GERD; embolization; GEJ; Enteryx; hematuria

# **ACKNOWLEDGEMENTS**

We would like to thank Megan Griffiths, scientific writer for the Imaging Institute, Cleveland Clinic, Cleveland, Ohio, for her help with revising the manuscript.

# Online access

This publication is online available at: www.radiologycases.com/index.php/radiologycases/article/view/1861

# Peer discussion

Discuss this manuscript in our protected discussion forum at: www.radiolopolis.com/forums/JRCR

# **Interactivity**

This publication is available as an interactive article with scroll, window/level, magnify and more features.

Available online at www.RadiologyCases.com

Published by EduRad



www.RadiologyCases.com