Osteoid osteoma of the femur: masquerading the tethered cord syndrome

Amit Agrawal^{1*}, Pankaj J Banode², Sandeep Srivastava³, Anil Sunkara⁴

- 1. Department of Surgery, Datta Meghe Institute of Medical Sciences, Sawangi, India
- 2. Department of Radiology, Datta Meghe Institute of Medical Sciences, Sawangi, India
- 3. Department of Orthopedics, Datta Meghe Institute of Medical Sciences, Sawangi, India
- 4. Department of Surgery, Datta Meghe Institute of Medical Sciences, Sawangi, India
- * Correspondence: Dr. Amit Agrawal, Datta Meghe Institute of Medical Sciences, Sawangi (Meghe), Wardha-442005, Maharashtra, India (Maramitagrawal@gmail.com)

Radiology Case. 2009 Apr; 3(4):5-8 :: DOI: 10.3941/jrcr.v3i4.135

ABSTRACT

We present an illustrative case of osteoid osteoma of the femur, in an 11 year old male child where the clinical features were masquerading the diagnosis of tethered cord syndrome and lead to the delay in diagnosis.

CASE REPORT

CASE REPORT

INTRODUCTION

Osteoid osteoma is a benign bone tumor, most commonly located in the femur or tibia and an infrequent but important cause of musculoskeletal pain (that characteristically responds to mild analgesics) in children and young adults. (1-5) However it can be difficult to make an early diagnosis, particularly when these lesions present with neurological signs and symptoms. (2,5,7) We present an illustrative case of osteoid osteoma where the clinical features were masquerading the diagnosis of tethered cord syndrome and lead the delay in diagnosis.

CASE REPORT

11 year male child presented with pain in right lower limb starting from the hip and radiating to the knee and ankle of three year duration. It was more at night and was relived by analgesics. The parents also noticed the progressive and diffuse wasting (Fig. 1) of the right thigh and leg. There was no history of fall. There was history of mild fever for 2-3 days that could subside with medication. He was seen at a peripheral hospital for last one and half year and was

diagnosed to have tethered cord syndrome and investigated accordingly. His X-ray hip (one half year back) was apparently interpreted normal (Fig. 2A). His lumbo-sacral spine MRI was normal. There was no history of bowel/bladder disturbances or weakness in the left lower limb. His general and systemic examination was normal. Higher mental functions, cranial nerves and motor and sensory examination in upper limbs and left lower limb was normal. There was gross wasting of the left thigh and leg muscles (Fig. 1). Motor power was grade 4/5 in right lower limb with diminished reflexes. Plantar reflex was flexor. There were no sensory deficits. Based on these findings the diagnosis of tethered was questioned and a repeat X-ray of the hip joints was performed that showed a cortical based lytic lesion in the right proximal femoral diaphysis with sclerotic margins suggestive of osteoid osteoma (Fig. 2B). The CT scan confirmed the diagnosis (Fig. 3).

DISCUSSION

Based on the clinical features, mode of presentation, and site of the lesion, patients with osteoid osteoma can present with neurological problems (predominantly disturbance of gait www.RadiologyCases.com

and muscle wasting, with pain being a less prominent feature), orthopedic problems (hip or leg pain), without neurological symptoms or signs (only local or referred pain) and with a palpable bony swelling that can be associated with localized pain. (6) When osteoid osteoma patients present with radicular pain and neurological signs particularly atrophy, weakness, and diminished deep tendon reflexes of the affected limb, (2,6-8) than these can simulate lumbar spinal disease resulting in unnecessary neuroradiological investigations. (7,9) This can be partly because the characteristic radiological findings may not appear until late in the course of the disease. (5,6) Radiographically osteoid osteoma is visualized as a radiolucent nidus with a moderate reactive sclerotic rim. (10) High resolution CT scan will reveal well a defined sclerotic lesion with a central lucency suggestive of osteoid osteoma and is a specific and sensitive imaging modality for the diagnosis. (4,6,11) High-resolution images, thin section MR imaging help to clearly identify the nidus as well to visualize the reactive edema surrounding the lesion. (12) On MR imaging, the nidus appears as low or intermediate signal on T1-weighted images, variable signal on T2-weighted images, variable contrast enhancement after IV gadolinium administration and there may be associated, high signal in the bone marrow and soft-tissue abnormalities on T2- weighted images adjacent to the osteoid osteoma. (13) Initially it was recognized that osteoid osteoma can present with a wide spectrum of MR signal appearances and may instead point toward diagnoses of more aggressive tumors or infections that would lead to misdiagnosis. (14-17) This could be partly explained by the use of non-contrast enhanced MR imaging techniques, insufficient spatial resolution and obscuration by surrounding marrow and periosteal edema and a static nondynamic mode used in gadolinium-enhanced MR imaging. (18) Recently MR imaging with higher spatial resolution techniques has demonstrated a nidus in all the patients (n=10) of with suspected osteoid osteoma and outperformed CT in two (out of five) patients. (19) It has also been demonstrated that dynamic gadolinium-enhanced MR imaging can depict osteoid osteomas with greater conspicuity than non-enhanced MR imaging techniques and with equal conspicuity compared with thin-section CT. (19) Technetium labeled MDP (Tc-99m-MDP) bone scan in osteoid osteoma demonstrates increased radiotracer on scintigraphy with increased uptake on bloodflow, blood-pool and delayed phases. The nidus is characterized by an intense area of radiotracer uptake and the sclerotic bone less intense uptake, a pattern has been called double-density sign virtually pathognomonic of osteoid osteoma. This helps to differentiate these lesions form osteomyelitis (has a more uniform pattern of radiotracer uptake), and an abscess cavity (that may actually have decreased radiotracer uptake). (20,21) The initial management of osteoid osteoma consists of oral administration of nonsteroidal anti-inflammatory analgesics (NSAIDs). Definitive management of osteoid osteoma consists of en bloc excision of the tumor including nidus and some surrounding bone. (22) Apart from en-bloc resection, intralesional resection and percutaneous excision or destruction of the nidus, arthroscopic removal of the lesion in intra-articular locations, (1) CTguided percutaneous RF ablation of osteoid osteomas using the water-cooled probe (23) and CT-guided thermo-ablation with radiofrequency (3) can be performed. Diagnosis of osteoid

osteoma requires an accurate clinical history and most importantly an awareness of the possibility of the diagnosis. (6)

TEACHING POINT

Osteoid osteoma is an infrequent but important cause of musculoskeletal pain, however it can be difficult to make an early diagnosis, particularly when these lesions present with neurological signs and symptoms. In such cases the diagnosis of osteoid osteoma requires an accurate clinical history and most importantly an awareness of the possibility of the diagnosis.

ABBREVIATIONS

CT - Computerized tomography

MDP - Methylene diphosphonate

MRI - Magnetic resonance imaging

NSAIDs - Non-steroidal anti-inflammatory analgesics

RF - Radiofrequency

REFERENCES

- 1. Gunes T, Erdem M, Bostan B, Sen C, Sahin SA. Arthroscopic excision of the osteoid osteoma at the distal femur. Knee Surg Sports Traumatol Arthrosc. 2008;16(1):90-3.
- 2. Hsich GE, Davis RG, Darras BT. Osteoid osteoma presenting with focal neurologic signs. Pediatr Neurol. 2002;26(2):148-52.
- 3. Matera D, Campanacci DA, Caldora P, Mazza E, Capanna R. Osteoid osteoma of the femur with a double nidus: a case report.[Article in English, Italian] Chir Organi Mov. 2005;90(1):75-
- 4. Hirsch W. Osteoid osteoma of the tibia. PedRad [serial online] vol 2, no. 11. URL: www.PedRad.info/?search=20021110232741
- Sorge I. Vertebral Osteoid Osteoma. PedRad [serial online] vol 4, no. 2. URL: www.PedRad.info/?search=20040220080910
- Kiers L, Shield LK, Cole WG. Neurological manifestations of osteoid osteoma. Arch Dis Child 1990; 65: 851-855
- 7. Rushton JG, Mulder DW, Lipscomb PR. Neurologic symptoms with osteoid osteoma. Neurology 1955;5:794-7.
- 8. Black JA, Levick RK, Sharrard WJW. Osteoid osteoma and benign osteoblastoma in childhood. Arch Dis Child 1979; 54:459-65.
- 9. Nishikawa T, Iguchi T, Honda H, Harada T, Kurosaka M, Mizuno K. Primary bone tumors of the femur presenting with spinal symptoms: a report of two cases and review of the literature. J Spinal Disord. 2000;13(4):360-4.
- 10. Sofka CM, Saboeiro GR, Schneider R. Magnetic Resonance Imaging Diagnosis and Computed Tomography-Guided Radiofrequency Ablation of Osteoid Osteoma. HSS J. 2006; 2(1): 55–58.
- 11. Zerjavic NL, Potocki K, Prutki M, Curkovic B, Babic-Naglic D, Soldo-Juresa D. [Late diagnosis of intraarticular osteoid osteoma treated as hip osteoarthritis—case report and review of the literature][Article in Croatian] Reumatizam. 2006;53(1):33-6.

www.RadiologyCases.com

- 12. Ehara S, Rosenthal DI, Aoki J, Fukuda K, Sugimoto H, Mizutani H, Okada K, Hatori M, Abe M. Peritumoral edema in osteoid osteoma on magnetic resonance imaging. Skelet Radiol. 1999;28(5):265–270.
- 13. Assoun J, Richardi G, Railhac JJ, Baunin C, Fajadet P, Giron J, Maquin P, Haddad J, Bonnevialle P. Osteoid osteoma: MR imaging versus CT. Radiology. 1994;191(1):217-23.
- 14. Davies M, Cassar-Pullicino VN, Davies AM, McCall IW, Tyrrell PN. The diagnostic accuracy of MR imaging in osteoid osteoma. Skeletal Radiol. 2002;31(10):559-69.
- 15. Goldman AB, Schneider R, Pavlov H. Osteoid osteomas of the femoral neck: report of four cases evaluated with isotopic bone scanning, CT, and MR imaging. Radiology 1993; 186:227–232.
- 16. Lefton DR, Torrisi JM, Haller JO. Vertebral osteoid osteoma masquerading as a malignant bone or soft-tissue tumor on MRI. Pediatr Radiol 2001; 31:72–75.
- 17. Woods ER, Martel W, Mandell SH, Crabbe JP. Reactive soft-tissue mass associated with osteoid osteoma: correlation of MR imaging features with pathologic findings. Radiology 1993; 186:221–225.
- 18. Liu PT, Chivers FS, Roberts CC, Schultz CJ. Beauchamp CP. Imaging of Osteoid Osteoma with Dynamic Gadoliniumenhanced MR Imaging. Radiology 2003; 227:691–700
- 19. Spouge AR, Thain LM. Osteoid osteoma: MR imaging revisited. Clin Imaging 2000; 24:19–27.
- 20. Helms CA. Osteoid osteoma: The double density sign. Clin Orthop Relat Res. 1987 Sep;(222):167-73.
- 21. Smith FW, Gilday DL. Scintigraphic appearances of osteoid osteoma. Radiology, 1980;137:191-5.
- 22. Jaffe HL, Lichenstein L. Osteoid osteoma. Further experience with this benign tumor of bone with special reference to cases showing the lesion in relation to shaft cortices and commonly misclassified as instances of sclerosing nonsuppurative osteomyelitis or cortical-bone abscess. J Bone Jotnt Surg [Am] 1940;22:645-82.
- 23. Peyser A, Applbaum Y, Khoury A, Liebergall M, Atesok K. Osteoid osteoma: CT-guided radiofrequency ablation using a water-cooled probe. Ann Surg Oncol. 2007;14(2):591-6.

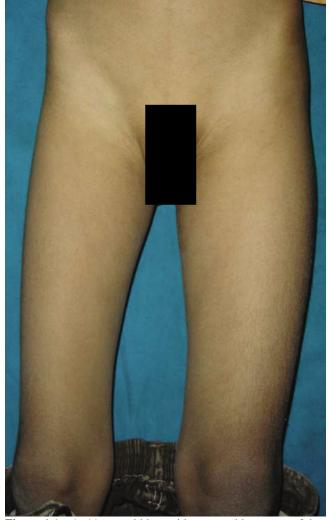

Figure 1 (top): 11 year old boy with an osteoid osteoma of the femur masquerading the tethered cord syndrome. Clinical photograph showing diffuse wasting of right vastus lateralis, vastus medialis, and gastrocnemius muscles

Figure 2 (bottom): Initial X-ray (AP view) (A) femur was apparently normal however, in retrospective it showed a faint ill-defined sclerotic lesion (arrow), latest x-ray (B) showed a cortical based well defined lytic lesion in the right proximal femoral diaphysis with sclerotic margins (arrow).

FIGURES

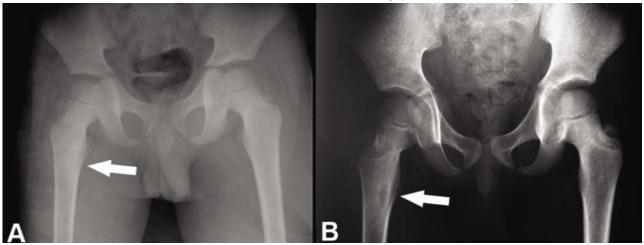

www.RadiologyCases.com

Journal of Radiology Case Reports

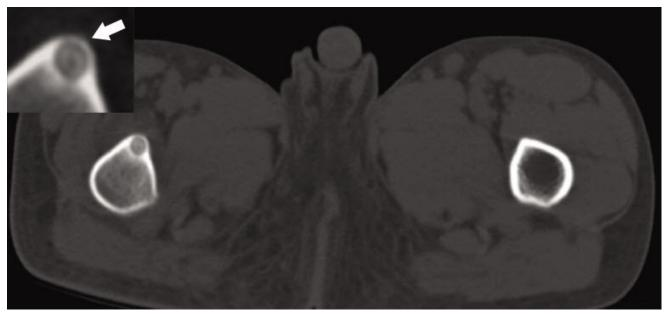

Figure 3: 11 year old boy with an osteoid osteoma of the femur masquerading the tethered cord syndrome. Non-contrast CT scan in bone window showing a well defined, round cortical lesion in the medial subtrochanteric area with a lucent center and a calcified nidus (inset showing enlarged view)

KEYWORDS

Osteoid osteoma, tethered cord syndrome, pediatric tumor, femur

Online access

This publication is online available at: www.radiologycases.com/index.php/radiologycases/article/view/135

Interactivity

This publication is available as an interactive article with scroll, window/level, magnify and more features.

Available online at www.RadiologyCases.com

Published by EduRad

